

Neurovascular sequestration in paediatric *P. falciparum* malaria is visible clinically in the retina

Valentina Barrera,^{1,*†} Ian J. C. MacCormick,^{1,2,†} Gabriela Czanner,^{1,3} Paul S. Hiscott,¹ Valerie A. White,⁴ Alister G. Craig,⁵ Nicholas A. V. Beare,^{1,6} Lucy H. Culshaw,¹ Yalin Zheng,¹ Simon C. Biddolph,⁷ Danny A. Milner Jr,⁸ Steve Kamiza,⁹ Malcolm E. Molyneux,^{2,5} Terrie E. Taylor^{10,11} and Simon P. Harding.^{1,6}

1. Dept. of Eye and Vision Science, Institute of Ageing and Chronic Disease, University of Liverpool, 6 West Derby Street, Liverpool L7 8TX, UK

2. Malawi-Liverpool-Wellcome Trust Clinical Research Programme, College of Medicine, Box 30096, Chichiri, Blantyre 3, Malawi

3. Department of Biostatistics, Institute of Translational Medicine, University of Liverpool, 1-5 Brownlow Street, Liverpool L69 3GL, UK

4. Dept. of Pathology and Laboratory Medicine and Ophthalmology and Visual Science, University of British Columbia and Vancouver General Hospital, 910 West 10th Avenue, Vancouver, BC, Canada V5Z 4E3

5. Liverpool School of Tropical Medicine, Pembroke Place, Liverpool, L3 5QA, UK

6. St. Paul's Eye Unit, Royal Liverpool University Hospital, Prescot Street, Liverpool, L7 8XP, UK

7. National Specialist Ophthalmic Pathology Service, Royal Liverpool University Hospital, Prescot Street, Liverpool, L7 8XP, UK

8. Center for Global Health, American Society for Clinical Pathology, 33 West Monroe Street, Chicago IL 60603-5671, USA

9. Dept. of Histopathology, University of Malawi College of Medicine, P/Bag 360, Chichiri, Blantyre 3, Malawi

10. Blantyre Malaria Project, College of Medicine, University of Malawi, Box 32256, Chichiri Blantyre 3, Malawi

11. Dept. of Osteopathic Medical Specialties, College of Osteopathic Medicine, Michigan State University, 909 Fee Road, B309-B W. Fee Hall, East Lansing, MI 48824, USA.

[†] These authors contributed equally to this work.

* Corresponding author: Dr Valentina Barrera

Department of Eye and Vision Science, Institute of Ageing and Chronic Disease, William Henry Duncan Building, University of Liverpool, 6 West Derby Street, Liverpool L7 8TX, UK.

E-mail: v.barrera@liverpool.ac.uk

Tel: +44 (0)151 794 9053

Fax: +44 (0)151 795 8420

Running title: Visible sequestration in malaria

Keywords: malarial retinopathy; *Plasmodium falciparum* cerebral malaria; sequestration; paediatric coma; neurovasculature; blood-retinal barrier.

Abbreviations: AQP4 = aquaporin-4; BBB = blood brain barrier; BRB = blood retinal barrier; CM = cerebral malaria; CNP= capillary non-perfusion CNP; FA = fluorescein angiography; FGN = fibrinogen; GFAP = glial fibrillary acidic protein; HZ = haemozoin; H&E = haematoxylin and eosin; ICAM-1 = intercellular adhesion molecule 1; IHC = immunohistochemistry; MR = malarial retinopathy; PDGFR β = platelet derived growth

50 factor receptor β ; pRBC = parasitised red blood cell; RBC = red blood cell; SMA = smooth

51 muscle actin; VEGFR = vascular endothelial growth factor receptor

52

53 **Counts:**

54 Title 99 characters with spaces (max 120)

55 Running title 32 characters

56 Abstract 144 words (max 150)

57 Main text 5372 words

58

ABSTRACT

Retinal vessel changes and retinal whitening, distinctive features of malarial retinopathy, can be directly observed during routine eye examination in children with *P.falciparum* cerebral malaria. We investigated their clinical significance and underlying mechanisms through linked clinical, clinicopathological and image analysis studies. Orange vessels and severe foveal whitening (clinical examination, n=817, OR, 95% CI: 2.90, 1.96-4.30; 3.4, 1.8-6.3, both p<0.001), and arteriolar involvement by intravascular filling defects (angiographic image analysis, n=260, 2.81, 1.17-6.72, p<0.02) were strongly associated with death. Orange vessels had dense sequestration of late stage parasitised red cells (histopathology, n=29; sensitivity 0.97, specificity 0.89) involving 360° of the lumen circumference, with altered protein expression in blood-retinal barrier cells and marked loss/disruption of pericytes. Retinal whitening was topographically associated with tissue response to hypoxia. Severe neurovascular sequestration is visible at the bedside and is a marker of severe disease useful for diagnosis and management.

Introduction

Paediatric cerebral malaria (CM) is a frequently fatal complication of *Plasmodium falciparum* malaria that disproportionately afflicts children in sub-Saharan Africa; the WHO Malaria Report estimated that malaria killed 429,000 people worldwide in 2016, about 70% of whom were African children under 5 years of age (World Malaria Report 2016). CM is clinically defined as peripheral parasitaemia with coma not directly attributable to convulsions, hypoglycaemia, meningitis, or any other identifiable cause (1). This definition is broad and is likely to over-diagnose a significant proportion of cases. The presence of a retinopathy known as malarial retinopathy (MR), and described by us with other colleagues (2-5), increases specificity when included in the diagnostic criteria (6-8).

Sequestration of parasitised red blood cells (pRBC) in the cerebral neurovasculature is the key underlying pathophysiological feature in *P. falciparum* CM (9). Unlike in the brain, the degree and location of neurovascular abnormalities can be observed clinically in the retina using routinely available ophthalmological techniques (5). Features comprise orange or white retinal vessels, patchy or confluent retinal whitening and white centred retinal haemorrhages (Figure 1). Severity of MR predicts the risk of death and duration of coma (4, 10, 11).

The management of *P. falciparum* malaria is changing. The incidence has fallen but is notoriously difficult to enumerate. Clearly malaria is still causing significant numbers of deaths each year despite widespread use of artesunate-based combination therapies and moves to improve the early diagnosis of CM in district general hospitals (World Malaria Report 2016). New diagnostic and therapeutic interventions are being developed and tested. Our group has developed an automated algorithm platform for the detection of MR from colour photographs (12).

We with other colleagues have previously reported descriptive pathological investigations of the features of MR (13) including clinical associations (14) and suggesting mechanisms. We

have previously hypothesised that the orange vessels in the retina (13) and the intravascular material seen on fluorescein angiography may indicate sequestration (15) but definitive evidence is required. We have previously identified that retinal whitening is caused by capillary nonperfusion but the relationship of this nonperfusion to sequestration is unclear. We studied orange and white vessels and retinal whitening to understand sequestration and its effects on the retina, and to inform clinical management of CM. We addressed these complex questions in a large series of children with CM recruited over 15 years all of whom had retinal examinations (clinical dataset), and in two subgroups, one comprising children who died and from whom eyes were available for histopathology (clinicopathology dataset) and a second of children who underwent retinal angiography (image analysis dataset). Findings from other cohorts and subcohorts from our programme have been reported previously by our group, addressing other research questions. The further analysis of our clinical dataset is an extension of our previous association study while all other analyses presented in this manuscript are new.

Results

Correlation of vessel discolouration with disease outcome (clinical dataset)

We investigated the clinical significance of orange vessels seen in children admitted between 1999 and 2014 who had a retinal examination within 24 hours of admission and who were retinopathy-positive. Representative clinical photographs are in Figure 1. Figure 1 supplement 1, shows the patient allocation of 1684 children admitted to the paediatric research ward.

The groups of subjects who did ($n=1160$) and did not ($n=515$) have an admission retinal exam were compared to assess possible selection bias (Supplementary file 1). Subjects who did not have an admission retinal exam were likely to have a higher serum lactate concentration ($p<0.001$) and were more likely to die ($p<0.006$). They were on average 5 months younger ($p<0.001$) and 0.2 kg lighter ($p<0.01$) than those who had retinal examinations.

817 subjects had retinopathy positive CM on admission. 137 (16.8%) died with the time from admission to death less than 24 hours for the majority. In 663 subjects, data were available recording the time taken to recover consciousness, and of these 200 (30.2%) reached Blantyre Coma Score (BCS) $\geq 3/5$ within 12 hours, 214 (32.3%) did so between 12 and 24 hours, and 249 (37.6%) took over 24 hours. Missing data were low at $<10\%$ for most variables apart from: blood lactate ($\sim 20\%$), HIV status (15%), disc hyperaemia (12%).

Unadjusted associations between the presence and severity of clinical ophthalmoscopic features (Figure 1) and death in $n=817$ with MR-positive CM, and admission eye examination, are shown in Table 1. Papilloedema (odds ratio (OR) 2.29, 95% confidence interval 1.55-3.38, $p<0.001$) and disc hyperaemia (OR 1.73, 1.15-2.62, $p<0.01$), both indicators of brain swelling, were more likely in those who died. White cell count and blood

HRP2 concentration had statistically significant associations with death, but with very small effect sizes (OR very close to 1).

The presence of visible orange vessels on ophthalmoscopy (Figure1 C-D) was significantly associated with death (OR 2.90, 1.96-4.30, $p<0.001$) as was severe foveal whitening ($>2/3$ foveal area; OR 3.40, 1.80-6.30, $p<0.001$; simple logistic regression; Table 1). When including potential confounders (age, WCC, HRP2, lactate, papilloedema - see Materials and Methods) in a multivariable regression model for the presence of the two retinal features with death, we found similar ORs and significance (orange vessels: OR 2.85, 1.72-4.74, $p<0.001$, $n=549$; foveal whitening: OR 3.57, 1.57-8.13, $p=0.002$, $n=615$).

Clinicopathological characterisation of retinal intravascular material (clinicopathology dataset)

29 cases from the autopsy archive met the inclusion criteria for our clinicopathological study of the nature and effects of retinal intravascular material; details of the dataset are given in Table 2, and records of pre-mortem retinal clinical examination in Table 3. 21 of 29 patients had MR (Grade 1 $n=5$, Grade 2 $n=16$). In all MR-positive cases, intracerebral and intraretinal sequestration of parasitised red blood cells (pRBC) post-mortem exceeded 23% of capillaries and venules, consistent with a histological diagnosis of CM (6, 8). Autopsy confirmed a cause of death different from CM in the eight MR-negative control patients (Grade 0). 12 out of the 29 autopsy cases were HIV positive.

We investigated the nature of the intravascular material identifiable clinically and pathologically, primarily by colour changes in venules and capillaries, in 12 out of 21 MR positive patients (Figure 2A-B). Intravascular filling defects (IVFD) within the blood column were identified in retinal venules on all the five cases with fluorescein angiography (FA) available. Orange and white microvessels (cases=12, vessels=212) were sampled using

manual microdissection techniques (dotted white lines, Figure 2A), and compared microscopically to clinically normal vessels (cases=8, vessels=200) in different retinal segments of the same case or from different specimens across Grade 1 and Grade 2 MR groups. All orange vessels exhibited pigmented pRBCs sequestered in layers on the endothelium at the margin of the vessel lumen, with a blood column consisting of uninfected RBCs in the centre of affected vessels (Figure 2C, Figure 3). These vessels were occasionally surrounded by extravasated RBCs in the absence of clinically visible haemorrhage. White vessels (usually distended capillaries) contained primarily extraerythrocytic haemozoin (HZ) and some remnants of pRBC; non-parasitised RBCs were absent. Fibrin polymers were detected in retinal capillaries and venules (Figure 3 supplement 1). All vessels that appeared normal, during clinical and gross examination, lacked these features (Figure 2D).

H&E analysis of orange intravascular material (n=3 cases) showed aggregates containing both abundant sequestered pigmented (late stage) pRBCs and non-parasitised RBCs in venules (Figure 2C, Figure 3 A-B). These clusters of pRBC were not observed in vessels without FA filling defects from the remaining two MR positive cases for which FA was available.

We investigated the relationship between severity/extent of late stage pRBCs and presence of visible orange discolouration in nine MR-positive cases (n=412 vessels studied; Table 4). Vessels with sequestered late stage pRBCs involving 360° of the circumference of the vessel lumen were strongly associated with the presence of orange discoloration (Table 4).

Sensitivity and specificity for orange discoloration as an indicator of this extent of sequestration were 0.97 (95% confidence interval: 0.94 to 0.99) and 0.89 (0.84 to 0.93) respectively with positive and negative predictive values of 0.88 (0.83 to 0.92) and 0.98 (0.94 to 0.99).

Tissue effects of retinal neurovascular sequestration

We studied the effects of pRBC sequestration on cellular vessel wall components in MR-positive and negative cases, in vessels with and without sequestered pRBCs in matched tissue sections assessing presence/absence of continuous (annular) immunostaining. In both Grades 1 and 2 MR-positive cases intraretinal sequestration was significantly associated with reduced expression in retinal microvessels of the endothelial cell membrane glycoprotein CD34, the pericyte structural protein smooth muscle actin (SMA) and the signalling molecule platelet derived growth factor receptor β (PDGFR β) (Figure 4, all $p < 0.005$); SMA was only reported for venules as it does not produce an annular staining pattern in normal capillaries. The proportions of continuous immunostaining in capillaries and venules, with and without pRBC sequestration respectively (means \pm SD), were: CD34, $14 \pm 9\%$ and $90 \pm 10\%$; SMA $11 \pm 10\%$ and $65 \pm 25\%$; PDGFR β $19 \pm 15\%$ and $77 \pm 18\%$ (all $p < 0.005$). These findings are consistent with marked altered cell function or loss in pericytes and endothelial cells of vessels with pRBC sequestration. To explore the impact of pericyte dysfunction on vessel stability, we tested for an association between reduced immunostaining and presence of retinal haemorrhages. Percentages of vessels with normal PDGFR β staining were significantly less in MR positive cases with haemorrhages (18%) than those without (39%; $n = 21$, $p < 0.05$).

Glial cells (principally astrocytes and Müller cells) surrounding venules and capillaries affected by severe pRBC sequestration were studied in 10 of 21 (48%) MR-positive cases (Figure 5 A-D). There were statistically significant increases in perivascular astrocyte intercellular adhesion molecule 1 (ICAM-1) ($p = 0.003$) and Müller cell cytoskeletal component glial fibrillary acidic protein (GFAP) ($p = 0.034$), markers for early (4-12 hours) and late (after 24 hours) glial activation respectively (16, 17). No MR-negative cases showed perivascular ICAM-1 or GFAP immunoreactivity. ICAM-1 tissue staining was also associated with the presence of discoloured vessels (Figure 4A, all Fisher exact tests $p < 0.05$),

compared to normal vessels where ICAM-1 was restricted to the endothelium (Figure 5B). Müller cell GFAP immunoreactivity was observed in 8 of the 21 (38%) cases with MR (Figure 5C) versus MR negative cases (Figure 5D) where staining was restricted to the first retinal layer.

Pathogenesis of retinal whitening

To test the hypothesis that retinal whitening is due to hypoxia-induced cellular oedema (18), we compared the proportions and distribution of the tissue hypoxia and intracellular oedema markers VEGFR1 and AQP4 respectively (19, 20), in MR-positive and negative cases.

MR-positive cases showed increased expression of VEGFR1 immunoreactivity in both central and peripheral retina. VEGFR1 immunostaining was primarily localised in the inner retina (Figures 6A, B) (ganglion cell (primarily in the macula) and inner nuclear cell bodies and synapses) and values were positively correlated with increasing severity of whitening for all these cells (Figure 6C $p<0.05$, $p<0.001$) and for macular ganglion cell layer with worse MR (Figure 6D, $p<0.001$).

AQP4 expression levels were generally more intense in MR-positive cases with whitening (Figure 1B) than those without (Figure 7, Figure 7 supplement 1). High AQP4 staining levels were found in glial cells, including Müller cells, in the nerve fibre layer (NFL) and outer plexiform layer (21) in the macula (Figure 7 A, B) and temporal periphery (Figure 7 supplement 1 A, B). Densitometry analysis showed significantly higher AQP4 levels for macula and temporal periphery (Figures 7C and supplement 1C, ANOVA test, $p<0.05$ except moderate whitening). There were statistically significant associations also between AQP4 staining pattern and MR grade (Figures 7D and supplement 1D). In addition to the association found between tissue whitening, VEGFR1 and AQP4 expression levels, in 44% and 68% of MR-positive cases (macula and periphery respectively) intravascular thrombi

were co-localised with retinal whitening (Figure 3 supplement 1A-C; $p < 0.05$ for periphery only).

Fluorescein angiography and image analysis study of retinal sequestration (image analysis dataset)

260 subjects with MR-positive CM underwent retinal FA on the day or day after admission between 2009 and 2014. A representative FA of IVFD is shown in Figure 1B, the dataset in Figure 8 and the rates and location of IVFD in Table 5). The topographical correlation between ophthalmoscopic and angiographic features of IVFD is illustrated in Figure 9. IVFD occurred frequently in the retinal venules (large 80.2%, small 98.0%, post capillary 98.3%). There was no association between sequestration in post-capillary venules and survival (OR 0.23, 0.054-1.02, $p = 0.053$). Conversely sequestration was infrequent in the arterioles but with significant associations with death for large arteriole sequestration (OR 2.81, 1.17-6.72, $p < 0.02$), and non-significant association for precapillary arterioles (OR 2.47, 0.94-6.45, $p = 0.065$) (see Table 5 and Figure 9). Similar findings were found for time to recovery of consciousness (binomial regression coefficient, 95% CI): precapillary arterioles (0.32, 0.094-0.55, $p < 0.01$), small arterioles (0.30, 0.093-0.51, $p < 0.01$), large arterioles (0.38, 0.076-0.68, $p < 0.02$). Sequestration in the capillaries was frequently seen but was ungradeable in 62% of cases.

Quantitative image analysis of retinal sequestration

The results of our semi-quantitative image analysis to investigate the value of retinal sequestration to predict disease outcome are shown in Figure 10 including an example of the output from the algorithm (Figure 10A). Data were available on 251 eyes (1 eye per case) of whom 33 (13.1%) died. The mean ratio of affected:unaffected vessel was 41.9% in children who died and 37.8% in survivors. The distribution of ratios across the 251 eyes is shown in Figure 10B; the amount of IVFD in retinal vessels was higher in the patients who died in our

262 study, but the difference did not reach statistical significance (OR 18.05, 0.74-211.33,
263 $p < 0.08$).

Discussion

The clinicopathological findings from our unique cohort provide strong evidence that the orange appearance of retinal vessels in comatose children with a clinical diagnosis of CM is caused by sequestered late stage pRBCs. Our dataset of clinical outcomes, the largest to date, and our independently graded angiographic data show that this visible sequestration is strongly associated with death, with an increased risk with arteriolar involvement. The tissue effects of sequestration are widespread within the neurovascular unit including novel findings of severe loss/disruption of pericytes. Retinal whitening, also strongly associated with death, is associated with features of cytotoxic oedema, consistent with sequestration causing ischaemia.

We have used three datasets to investigate if the features seen clinically in the retina represent sequestration, which is the principal underlying pathophysiological event in *P. falciparum* malaria. Our data from 817 children point definitively to the importance of sequestration seen clinically as visible orange vessels, associated with a 2.71-fold increased odds of death. Our data add to previous work by us (4) but with greater confidence and with specific reference to orange vessels rather than all retinal vessel abnormalities.

The orange colour of the sequestered intravascular material appears to be due to a mix of sequestered late-stage pRBCs (containing haemozoin) adherent to the endothelium, surrounding a central narrowed blood column consisting of uninfected RBCs. Our numbers of cases and controls are typical for this type of pathological study and the numbers of vessels sampled were high. Our findings add to those reported by some of us previously (13) which described dehaemoglobinised RBCs in sequestration, by adding new topographical clinicopathology data. We found that sequestration involving 360° of the circumference of the vessel lumen was strongly associated with the presence of orange discoloration clinically. We think orange vessels can be considered as an indication of severe sequestration and as

such clinically extremely valuable. This severe sequestration is easily visible with indirect ophthalmoscopy after pupil dilation. Less severe sequestration may be detectable with the newly available technology of hand-held optical coherence tomography (OCT) of the retina.

Retinal capillary involvement, in contrast to orange vessels, appears to be a phenomenon in CM not associated with death. Clinically this is visible as white vessels and histologically predominantly as ruptured RBCs and extra-erythrocytic haemozoin, with no intact or non-parasitised RBCs. This feature was associated with non-perfusion on FA.

Our large fluorescein angiography (FA) study, which extended over eight seasons, shows that the retinal intravascular material was seen in nearly all MR-positive cases, especially the post-capillary and small venules (98.3% and 87.9% of gradeable vessels respectively). These findings are novel, whereas our and others' earlier data have been descriptive. Our grading method was unable to reliably identify capillaries, owing to the limitations of imaging in comatose young children and so we were unable to robustly investigate the capillaries angiographically. We believe that capillary involvement is typical of pRBC sequestration in the neurovasculature. Presence of intravascular material in the arterioles was much less likely (pre-capillary 58.4%, small 43.9%, large 15.3%). However arteriolar intravascular material was associated with longer recovery times ($p < 0.01$ - < 0.02) and greater risk of death, with involvement of the large arterioles conferring a 2.81-fold increased risk of death. It appears that the involvement of the arteriolar side can be taken as a clinical marker of severity, indicating a greater extent or load of sequestration. We have previously described the features of intraretinal material coining the term "intravascular filling defects". This FA term can now be replaced by "retinal sequestration".

We identified an association between sequestration and profound changes in the cells of the retinal neurovascular unit. These cells are critical to the preservation of BRB function (22) and the changes have important parallels in the brain, especially for swelling (23). Reduced

expression of CD34 in endothelial cells and of SMA and PDGFR β in pericytes indicates significant dysfunction of both cell types. Our pericyte data are novel; pericytes have not been extensively studied in malaria before, with only one study reporting pericyte vacuolation in adult fatal CM (24). Reduction of SMA immunoreactivity may be related to two pathological mechanisms: vessel dilatation with altered pericyte function, or pericyte loss. PDGF-signalling is critical for the survival of endothelium in physiological conditions (25). Pericytes are highly sensitive to hypoxia (26), especially in brain and retina where they are most abundant, and when vessels lose or develop abnormal pericytes they become hyperdilated, show signs of vessel dysfunction, and haemorrhage may occur (27). Within the MR cases, we found more retinal vessels with abnormal pericyte staining in those cases presenting with retinal haemorrhages than those cases without. Retina and brain present similar pathological features in CM, including haemorrhages (28). We found the same significant loss of pericytic SMA and PDGFR β in a further small analysis comparing brain microvessels in the presence of pRBC sequestration (median %, min-max% of vessels with SMA intact: 15%, 9-20%; PDGFR β : 13%, 6-24%) with non-parasitaemic vessels (SMA intact: 92%, 79-100%; PDGFR β : 96%, 91-100%) ($p < 0.001$ for all) ($n = 5$; Barrera V et al, unpublished). These data suggest that retina and brain may have similar dysfunction/loss of pericytes in fatal paediatric CM.

We also identified effects on astrocytes and Müller cells indicating wider effects on neural retinal cells than previously identified. Late reactive (17) GFAP was upregulated, but the greater effect was seen for the early-responsive (29) perivascular ICAM-1 perhaps reflecting the short survival time of children with fatal CM. Our group has also previously identified upregulation of β -amyloid precursor protein as evidence of axonal damage (14). These neuroglial effects of retinal sequestration are likely to be widespread and include disturbance

of tight junction regulation causing BRB/BBB breakdown with vasogenic oedema, an implicated pathway for brain swelling and death (6,30).

Retinal whitening is a key feature of MR. Our finding of whitening at the fovea conferring a 3.4-fold increased risk of death strengthens our previous findings (4). We have previously shown that retinal whitening is topographically associated with capillary non-perfusion and is found in watershed zones of the retina, sites of high metabolic demand (15), suggesting that tissue hypoxia is a principal pathogenic pathway (14).

Our immunohistochemistry data provide further evidence that the inner retina is affected by tissue hypoxia and intracellular oedema. Ganglion cells showed increased expression of VEGFR1 which, in combination with VEGF, is neuroprotective during ischaemia (31). Glia in retinal zones where whitening is mainly localised were found to express AQP4, a water channel protein linked to hypoxic oncotic swelling. This observation is supported by our previous electrophysiological study which showed abnormal B wave implicit time indicating inner retinal dysfunction in retinal whitening (32). This all supports inner retinal neuronal ischaemia as opposed to dysfunction of the outer retinal photoreceptors and choroidal circulation. Further studies with the OCT may shed new light on the retinal whitening.

We have some conflicting evidence on the importance on capillary non-perfusion (CNP). There are undoubted tissue effects of sequestration induced hypoxia in the vessel and extending into the neuroretina causing tissue swelling and opacification. However the whitening seen in capillaries was not associated with death, and sequestration seen in the post-capillary venules on FA, a frequent association with CNP, showed a trend for survival. Sequestration in post-capillary venules is more common than arterioles, and this suggests these children as a group were not as critically ill as those with sequestration extending additionally into arterioles.

362 So how can our findings affect the clinic management and future research directions in CM?

363 The detection of orange vessels on clinical examination has a high sensitivity and specificity

364 for a severe degree of sequestration which is associated with death. Sequestration detectable

365 on FA in the arterioles and especially the large arterioles is also predictive of death and

366 probably indicate a high parasite load. Orange vessels can be seen clinically with the indirect

367 and direct ophthalmoscope through a dilated pupil by a trained physician (6) but these skills

368 are mainly available in research or tertiary centres in malaria endemic areas (33). We have

369 with others recently developed MR detection algorithms offering a potential automated

370 diagnostic tool for severe malaria in district hospitals (12). Our new clinical markers of

371 severe disease and poor outcome (visible orange vessels and arteriolar involvement indicating

372 severe sequestration, and severe foveal whitening) should be a focus for diagnosis and

373 management. It should be recognised that including children without MR in clinical trials is

374 likely to reduce their power to detect an effect of an intervention on CM outcomes.

375 There is good evidence that the clinicopathological features of CM in retina parallel those

376 seen in the brain (8, 34): ring shaped haemorrhages (14, 35), pathology of sequestration,

377 associations between retinal features and death due to neurological pathways. Mendis K and

378 others (36) have argued that the long-term goal of eliminating malaria remains dependent on

379 continuing research and the development of new drugs and therapeutic strategies to sustain

380 control programs. Better identification and treatment of severe malaria will also be needed.

381 Our findings from manual and semi-automated image analysis provide an indication that

382 quantification of the load of retinal sequestration is promising as a useful metric in clinical

383 trials and merits further development to identify a severity cut-off.

384 The results we have presented in this paper from our long-term programme of research

385 strongly support the concept that sequestration can be identified clinically in the retina at the

386 bedside, and offer important new insights into the widespread effects of sequestration on the

387 neural microvasculature and cells of the neurovascular unit. This sequestration can be seen in
388 clinical practice at a critical time in the management of the comatose child in malaria
389 endemic areas offering opportunities to study the effects of new therapies, as well as an early
390 concrete diagnosis and a marker of severe disease.
391

392 **Materials and methods**

393 **Key Resources Table.** Antibodies used for immunohistochemistry analysis of the clinicopathology dataset

Antigen	Specificity	MR Feature	Manufacturer (clone); RRID [†]	Host* (class)	Ag retrieval †	Dilution ‡	Chromogen §	Staining quantification	Ref
VEGFR1	Retinal cell	Retinal whitening Tissue effects	Abcam (Y103); AB_778798	Rb mAb (IgG)	Heat (High pH)	1:2,000, 30 min RT	DAB	Automated	(18)
Aquaporin 4 (AQP4)	Neuroglia	Retinal whitening Tissue effects Intracellular edema	Abcam (EPR7040); AB_11143780	Rb mAb (IgG)	Heat (Low pH)	1:500, 60 min RT	AEC	Automated	(20)
Glial fibrillary acidic protein (GFAP)	Neuroglia (late activation)	Vessel discolouration	Dako; AB_2721928	Rb pAb	Proteinase K	1:2,000, o.n. 4°C	AEC	Manual	(17)
ICAM-1	Endothelium Neuroglia (early activation)	Vessel discolouration	Abcam (EP1442Y); AB_870702	Rb mAb (IgG)	Heat (High pH)	1:100, 30 min RT	DAB	Manual	(16)
CD61	Platelets and precursors	Retinal whitening Vessel discolouration	Thermo Scientific; AB_2721930	Ms mAb (IgG1)	Heat (High pH)	1:100, 32 min RT	DAB or AEC	Manual	(14)
CD34 (II)	Endothelium	Vessel discolouration	Dako (QBEnd- 10); AB_2721929	Ms mAb (IgG1k)	Heat (High pH)	1:100, 30 min RT	DAB	Manual	(18)
Smooth muscle actin	Pericyte (venules only)	Vessel discolouration	Dako (1A4); AB_2721931	Ms mAb (IgG2ak)	Heat (Low pH)	1:2,000, o.n. 4°C	AEC	Manual	(22)

(SMA)									
Platelet derived growth factor receptor β (PDGFR β)	Pericyte (signalling)	Vessel discolouration	Abcam (Y92); AB_777165	Rb mAb (IgG)	Heat (Low pH)	1:100, 30 min RT	DAB	Manual	(25)

394 | RRID: Research Resource Identifiers * Host: Rb=rabbit; Ms=mouse; mAb=monoclonal antibody; pAb=polyclonal antibody. † Ag retrieval:
395 heat-mediated antigen retrieval was performed in high pH solution (10mM Tris/1mM EDTA, pH 9.0) or low pH solution (trisodium citrate
396 10mM, pH 6.0). Proteinase K was from Dako (ready-to-use solution). ‡ Dilution and incubation time: RT=room temperature; o.n.=over night. §
397 Chromogen: AEC: 3-amino-9-ethylcarbazole; DAB=3,3'-diaminobenzidine. Reported references are from main manuscript.

Study design and setting

A research programme based in Queen Elizabeth Central Hospital (QECH) and the College of Medicine in Blantyre, Malawi since 1996 provided the setting for the study. A prospective cohort of children (clinical dataset) was recruited between 1999 and 2014. A subcohort was selected for ocular histopathology (clinicopathology dataset, 1999 - 2011) and a second recruited for retinal photography (image analysis dataset, 2006-2014).

Ethics

The core and specific studies all received approval from the research ethics committee at the University of Malawi College of Medicine P. 11/07/593, Michigan State University and the Royal Liverpool and Broadgreen University Hospital Trust n. 3690; research was performed in accordance with the Declaration of Helsinki. Written consent for the clinical eye examination was sought in English or in the language of the parent/guardian who gave permission on the patient's behalf. If a patient died, additional informed written consent for autopsy was sought from the parent/guardian (6, 37).

Subjects

Clinical dataset

Children admitted to the Paediatric Research Ward of QECH with coma and suspected CM who met the definition of CM: presence of coma (Blantyre Coma Score (BCS) ≤ 2) and *P. falciparum* parasitaemia, in the absence of any other identifiable cause of coma (including meningitis, hypoglycaemia, or postictal state of ≤ 2 hours) (6). After initial stabilisation by the admitting paediatrics team, cases had pupils dilated and were examined by binocular indirect ophthalmoscopy with standardised data recording (5). Demographic, clinical and outcomes data (survival, death, time to recovery of consciousness (BCS ≥ 3)) were recorded and analysed (Table 1) after dual entry as previously described (23). Peripheral parasitaemia,

haemoglobin levels and HIV-1 serological status were determined as previously described (6).

Clinicopathology dataset

Clinicopathological cases were identified from an autopsy study performed between 1996 and 2010, which enrolled children who died of CM and parasitaemic children who died of other causes. Autopsy was performed to international standards within 12 hours of death. Clinical diagnosis of CM was from *post-mortem* brain analysis (6). Specimens were obtained from the archive with: a full clinical eye examination performed during life, available severity grading of specific MR features, a clinical diagnosis of CM (see above), evidence of valid consent (see below). Key pathology methods are given here with further details available in Appendix 1.

Cases were allocated to three severity groups shown previously to reflect maturation stage and pigmentation of sequestered pRBC in the retinal capillaries and venules (8):

- Grade 0 - pRBC sequestration 0-20% of retinal microvessels post-mortem (and no extra-erythrocytic HZ deposition in retinal vessels), which also represents the cut-off value in the brain to confirm CM as the cause of death (6)
- Grade 1 - pRBC sequestration in 20%-60% of retinal microvessels and extra-erythrocytic HZ in $\leq 15\%$ of retinal vessels
- Grade 2 - severe pRBC sequestration ($>60\%$ of retinal microvessels) and $> 15\%$ contain extra-erythrocytic HZ (8)

Eye specimens were anonymised, coded and, after fixation in 10% v/v neutral buffered formalin, processed as previously described (8, 14). Specimens were opened either horizontally in the pupil-optic nerve (PO) plane. Retinal pathological features, such as orange/white vessel discoloration and intravascular material, were photographed and sampled using punch biopsies before wax embedding. Classification of the retinal zones used to

compare levels of histological markers with severity of MR features detected during grading is described in Appendix 2.

All histopathological observations were performed masked to MR status. Up to 100 sequential sections were cut for each specimen and stained for H&E, Martius-Scarlet-Blue, or immunohistochemistry. For detection of parasitic stage and elements in retinal vasculature, H&E stained sections were assessed for presence of pRBCs, and intra- and extra-erythrocytic HZ (8). Percentages of capillaries and venules parasitised were calculated per MR grade (means \pm SD reported): $6 \pm 5\%$ (grade 0); $54 \pm 12\%$ (grade 1); $87 \pm 16\%$ (grade 2).

Vascular endothelial growth factor receptor 1 (VEGFR1) and aquaporin-4 (AQP4) immunostaining were quantified by retinal layer, using a densitometry-based automated analysis method on eight randomly selected fields per section (see Appendix 1). For the vascular-related antigen markers (see Key Resources Table), the numbers of immunoreactive retinal vessels or segments were counted manually by one of the authors (VB) and at least one second independent observer (TF, SM or DG, see acknowledgments). At least 100 capillaries and venules were analysed in each case and an inter-observer error count of less than 10% considered acceptable, otherwise a third observer assessed the case.

Image analysis dataset

Children deemed by the admitting paediatrician to be sufficiently stabilised clinically underwent colour photography and FA following previously published protocols (4, 5, 15). Subjects were excluded if their guardians withdrew consent, if their clinical condition was deteriorating or rapidly improving to normal consciousness, or if the ophthalmologist was not available. A trained ophthalmologist graded the FA images against previously published protocols developed by the Liverpool Ophthalmic Reading Centre (38). Classification of retinal zones is described in Appendix 2 and used standardised validation procedures. The following were included: presence/absence, extent and distribution of whitening, vessel

discoloration (divided into orange and white vessels as per analysis), haemorrhages and papilloedema. An automated segmentation algorithm was developed (method described elsewhere (39)) to identify vessels with IVFD, applied to the macular image with best field definition and clarity from 1 eye of each case and analysed by proportion of vessel affected by IVFD/proportion not affected.

Statistics

Relationships between clinical dichotomous outcome and studied variables was first analysed using simple logistic regression. To test for confounding, a multivariable logistic regression model was fitted within the clinical dataset, adjusting for variables significant at $p < 0.01$ (Table 1) and including age. We did not include variables not fulfilling described by Greenland et al (40): coma score (part of the causal pathway to death) and retinal haemorrhages (orange vessels can evolve to haemorrhages due to sequestration affecting vessel stability). Potential bias due to missing data was investigated by comparison between subjects examined and not examined. Coma recovery time was truncated at zero and highly skewed with over dispersion, and so we used truncated negative binomial regression to estimate unadjusted associations with this outcome. Clinicopathological correlation analyses utilised data from the last clinical examination before death and one eye per subject. After quantitative evaluations were completed, specimen codes were broken and results compared to the clinical data. Continuous scale data were assessed for normal distribution with the Shapiro-Wilk test. When normality was satisfied, one-way ANOVA (with Bonferroni post-hoc correction) was used to compare continuous scale data across MR severity groups, or retinal layers. Spearman correlation (with significance at $p < 0.01$) was used to correlate a continuous scale variable with severity grades for macular and peripheral whitening. Fisher exact test was used to compare categorical variables (e.g. ICAM-1 or GFAP perivascular staining, discoloration presence/absence) and p values < 0.05 were considered significant after

adjustment where appropriate for multiple comparisons. SPSS Statistics 22 was used throughout.

Data availability

The anonymised datasets for this study – clinicopathology dataset (author: Valentina Barrera), clinical dataset (author: Ian MacCormick) and FA dataset (authors: Ian MacCormick and Yalin Zheng) – are stored at the University of Liverpool Research Data Management Archive (datasets archive created on 20/02/2018). Given the confidential nature of these data (clinical and histology images and clinical examination forms of the patients (with DOB, date of death, clinical parameters, cause of death), access is subject to reasonable request through the senior author, Simon P. Harding (sharding@liverpool.ac.uk), and to approval by the Malawi Malaria Consortium Data Oversight Committee (Terrie E. Taylor Director, Blantyre Malaria Project (ttmalawi@msu.edu) and SJ Gordon, Director and Chair Research Strategy Group, MLW Clinical Research Programme).

FUNDING INFORMATION

This work was supported by The Wellcome Trust (Harding et al. #092668/Z/10/Z) and Malawi-Liverpool-Wellcome Clinical Research Programme core (grant #084679/Z/08/Z). The Blantyre Autopsy Study was supported by The Wellcome Trust (Molyneux et al. #074125) and National Institutes of Health (Taylor et al. #5R01AI034969-11). The funders had no role in study design, data collection and analysis, decision to publish, or preparation of the manuscript.

ACKNOWLEDGMENTS

We thank the parents and guardians of the patients participating in the study. We thank Dr Simon J Glover for retinal examinations and data collection, and Drs Macpherson Mallewa,

522 Dr Karl Seydel and the nurses of the Paediatric Research Ward at the Queen Elizabeth
523 Central Hospital, Blantyre, Malawi, for caring for the patients. We thank Susan Lewallen for
524 her contribution to the evolution of concepts within the manuscript. We thank Mr Tobi
525 Fishpool, Miss Sohmal Musini and Mrs Duaha Ghafouri from University of Liverpool for
526 their assistance with the histopathology quantitative analysis.

527

528

529

References

1. Newton CR, Taylor TE, Whitten RO. Pathophysiology of fatal falciparum malaria in African children. *Am J Trop Med Hyg.* 1998;58(5):673-83.
2. Lewallen S, Taylor TE, Molyneux ME, Wills BA, Courtright P. Ocular fundus findings in Malawian children with cerebral malaria. *Ophthalmology.* 1993;100(6):857-61.
3. Hero M, Harding SP, Riva CE, Winstanley PA, Peshu N, Marsh K. Photographic and angiographic characterization of the retina of Kenyan children with severe malaria. *Arch Ophthalmol.* 1997;115(8):997-1003.
4. Beare NA, Southern C, Chalira C, Taylor TE, Molyneux ME, Harding SP. Prognostic significance and course of retinopathy in children with severe malaria. *Arch Ophthalmol.* 2004;122(8):1141-7.
5. Harding SP, Lewallen S, Beare NA, Smith A, Taylor TE, Molyneux ME. Classifying and grading retinal signs in severe malaria. *Trop Doct.* 2006;36 Suppl 1:1-13.
6. Taylor TE, Fu WJ, Carr RA, Whitten RO, Mueller JS, Fosiko NG, et al. Differentiating the pathologies of cerebral malaria by postmortem parasite counts. *Nat Med.* 2004;10(2):143-5.
7. Beare NA, Lewallen S, Taylor TE, Molyneux ME. Redefining cerebral malaria by including malaria retinopathy. *Future Microbiol.* 2011;6(3):349-55.
8. Barrera V, Hiscott PS, Craig AG, White VA, Milner DA, Beare NA, et al. Severity of Retinopathy Parallels the Degree of Parasite Sequestration in the Eyes and Brains of Malawian Children With Fatal Cerebral Malaria. *J Infect Dis.* 2015; 211(12): 1977-86.
9. Turner G. Cerebral malaria. *Brain Pathol.* 1997;7(1):569-82.
10. Lewallen S, Bronzan RN, Beare NA, Harding SP, Molyneux ME, Taylor TE. Using malarial retinopathy to improve the classification of children with cerebral malaria. *Trans R Soc Trop Med Hyg.* 2008;102(11):1089-94.

- 555 11. Beare NA, Taylor TE, Harding SP, Lewallen S, Molyneux ME. Malarial retinopathy:
556 a newly established diagnostic sign in severe malaria. *Am J Trop Med Hyg.* 2006;75(5):790-
557 7.
- 558 12. Joshi V, Agurto C, Barriga S, Nemeth S, Soliz P, MacCormick IJ, et al. Automated
559 Detection of Malarial Retinopathy in Digital Fundus Images for Improved Diagnosis in
560 Malawian Children with Clinically Defined Cerebral Malaria. *Scientific reports.*
561 2017;7:42703.
- 562 13. Lewallen S, White VA, Whitten RO, Gardiner J, Hoar B, Lindley J, et al. Clinical-
563 histopathological correlation of the abnormal retinal vessels in cerebral malaria. *Arch*
564 *Ophthalmol.* 2000;118(7):924-8.
- 565 14. White V, Lewallen S, Beare N, Molyneux M, Taylor T. Retinal pathology of pediatric
566 cerebral malaria in Malawi. *PLoS One.* 2009;4(1):e4317.
- 567 15. Beare NA, Harding SP, Taylor TE, Lewallen S, Molyneux ME. Perfusion
568 abnormalities in children with cerebral malaria and malarial retinopathy. *J Infect Dis.*
569 2009;199(2):263-71.
- 570 16. Lee SJ, Drabik K, Van Wagoner NJ, Lee S, Choi C, Dong Y, et al. ICAM-1-induced
571 expression of proinflammatory cytokines in astrocytes: involvement of extracellular signal-
572 regulated kinase and p38 mitogen-activated protein kinase pathways. *J Immunol.*
573 2000;165(8):4658-66.
- 574 17. Hiscott PS, Grierson I, Trombetta CJ, Rahi AH, Marshall J, McLeod D. Retinal and
575 epiretinal glia--an immunohistochemical study. *The British journal of ophthalmology.*
576 1984;68(10):698-707.
- 577 18. Kaur C, Foulds WS, Ling EA. Hypoxia-ischemia and retinal ganglion cell damage.
578 *Clinical ophthalmology.* 2008;2(4):879-89.

- 579 19. Marti HJ, Bernaudin M, Bellail A, Schoch H, Euler M, Petit E, et al. Hypoxia-induced
580 vascular endothelial growth factor expression precedes neovascularization after cerebral
581 ischemia. *Am J Pathol.* 2000;156(3):965-76.
- 582 20. Medana IM, Day NP, Sachanonta N, Mai NT, Dondorp AM, Pongponratn E, et al.
583 Coma in fatal adult human malaria is not caused by cerebral oedema. *Malar J.* 2011;10:267.
- 584 21. Chen M, Copland DA, Zhao J, Liu J, Forrester JV, Dick AD, et al. Persistent
585 inflammation subverts thrombospondin-1-induced regulation of retinal angiogenesis and is
586 driven by CCR2 ligation. *Am J Pathol.* 2012;180(1):235-45.
- 587 22. Kaur C, Foulds WS, Ling EA. Blood-retinal barrier in hypoxic ischaemic conditions:
588 basic concepts, clinical features and management. *Prog Retin Eye Res.* 2008;27(6):622-47.
- 589 23. Seydel KB, Kampondeni SD, Valim C, Potchen MJ, Milner DA, Muwalo FW, et al.
590 Brain swelling and death in children with cerebral malaria. *N Engl J Med.*
591 2015;372(12):1126-37.
- 592 24. Pongponratn E, Turner GD, Day NP, Phu NH, Simpson JA, Stepniewska K, et al. An
593 ultrastructural study of the brain in fatal *Plasmodium falciparum* malaria. *Am J Trop Med*
594 *Hyg.* 2003;69(4):345-59.
- 595 25. Armulik A, Abramsson A, Betsholtz C. Endothelial/pericyte interactions. *Circ Res.*
596 2005;97(6):512-23.
- 597 26. Kamouchi M, Ago T, Kuroda J, Kitazono T. The possible roles of brain pericytes in
598 brain ischemia and stroke. *Cellular and molecular neurobiology.* 2012;32(2):159-65.
- 599 27. Bergers G, Song S. The role of pericytes in blood-vessel formation and maintenance.
600 *Neuro-oncology.* 2005;7(4):452-64.
- 601 28. Greiner J, Dorovini-Zis K, Taylor TE, Molyneux ME, Beare NA, Kamiza S, White
602 VA. Correlation of hemorrhage, axonal damage, and blood-tissue barrier disruption
603 in brain and retina of Malawian children with fatal cerebral malaria. *Front Cell*

604 Infect Microbiol. 2015 Mar 16;5:18.

605 29. Ortinski PI, Dong J, Mungenast A, Yue C, Takano H, Watson DJ, et al. Selective
606 induction of astrocytic gliosis generates deficits in neuronal inhibition. *Nature neuroscience*.
607 2010;13(5):584-91.

608 30. Mohanty S, Benjamin LA, Majhi M, Panda P, Kampondeni S, Sahu PK, et al.
609 Magnetic Resonance Imaging of Cerebral Malaria Patients Reveals Distinct Pathogenetic
610 Processes in Different Parts of the Brain. *mSphere*. 2017;2(3).

611 31. Saint-Geniez M, Maharaj AS, Walshe TE, Tucker BA, Sekiyama E, Kurihara T, et al.
612 Endogenous VEGF is required for visual function: evidence for a survival role on muller cells
613 and photoreceptors. *PLoS One*. 2008;3(11):e3554.

614 32. Lochhead J, Movaffaghy A, Falsini B, Winstanley PA, Mberu EK, Riva CE, et al.
615 The effect of quinine on the electroretinograms of children with pediatric cerebral malaria. *J*
616 *Infect Dis*. 2003;187(8):1342-5.

617 33. Swamy L, Beare NAV, Okonkwo O, Mahmoud TH. Funduscopy in Cerebral Malaria
618 Diagnosis: An International Survey of Practice Patterns. *Am J Trop Med Hyg*. 2017:
619 Dec 26.

620 34. McCormick IJ, Beare NA, Taylor TE, Barrera V, White VA, Hiscott P, et al.
621 Cerebral malaria in children: using the retina to study the brain. *Brain*. 2014; 137(Pt 8):2119-
622 42.

623 35. Dorovini-Zis K, Schmidt K, Huynh H, Fu W, Whitten RO, Milner D, et al. The
624 neuropathology of fatal cerebral malaria in malawian children. *Am J Pathol*.
625 2011;178(5):2146-58.

626 36. Mendis K, Rietveld A, Warsame M, Bosman A, Greenwood B, Wernsdorfer WH.
627 From malaria control to eradication: The WHO perspective. *Trop Med Int Health*.
628 2009;14(7):802-9.

- 629 37. Milner DA, Valim C, Carr RA, Chandak PB, Fosiko NG, Whitten R, et al. A
630 histological method for quantifying Plasmodium falciparum in the brain in fatal paediatric
631 cerebral malaria. *Malar J.* 2013;12:191.
- 632 38. MacCormick IJ, Maude RJ, Beare NA, Borooah S, Glover S, Parry D, et al. Grading
633 fluorescein angiograms in malarial retinopathy. *Malar J.* 2015;14:367.
- 634 39. Zhao Y, MacCormick IJ, Parry DG, Beare NA, Harding SP, Zheng Y. Automated
635 Detection of Vessel Abnormalities on Fluorescein Angiogram in Malarial
636 Retinopathy. *Sci Rep.* 2015;5:11154.
- 637 40. Greenland S, Pearl J, Robins JM. Causal diagrams for epidemiologic research.
638 *Epidemiology.* 1999;10(1):37-48.

Figure legends

Figure 1 Principal features of malarial retinopathy (MR).

A: Montage image showing MR pathological features, including orange vessels (asterisks), white centred haemorrhages and whitening. **B:** corresponding fluorescein angiogram showing capillary nonperfusion (asterisks) mapping to retinal whitening. **C-D:** Colour fundus image of retinopathy positive eyes (C, right; D, left eye; eyes were from different cases) showing orange intravascular material in large (arrowheads), small and postcapillary venules (asterisks), and capillaries; note retinal whitening also present.

Figure 1 Supplement 1 Flow chart describing clinical dataset

Figure 2 Vessel changes in malarial retinopathy

A-B: Vessel colour changes (panels A-B) and intravascular filling defects (panel B, arrowheads) were identified during gross pathology examination (representative images of superior calotte and PO block from histology cases n. 5 and 7 respectively) N=12. Abnormal vessels have been sampled during gross pathology examination and analysed separately (see marked quadrant in panel A). **C-D:** H&E staining of parasitised venules from MR cases sampled by punch biopsies from a retinal quadrant with (panel C is showing the same orange vessel in panel A) and without (panel D, case n. 15) vessel discoloration. C: The margin of the vessel lumen has a near-complete layer of pigment-containing pRBCs (that stain less intensely pink than the adjacent non-parasitised RBC) on the endothelium. D: Mild sequestration of pRBCs which is marked by an arrowhead. Scale bars (50 μ m, C-D).

Figure 3 Severe pRBC sequestration in large venules and arterioles in MR with visible vessel discoloration. **A-B:** Longitudinal section of large retinal venule from retinal area affected by intravascular filling defects on fluorescein angiography (histopathology case no. 9) analysed

by H&E staining (A) and anti-fibrinogen IHC (B). Clusters of pRBC are seen within the vessel lumen and attached to the wall. **C:** Cross section of a large retinal arteriole with moderate pRBC sequestration (case n. 5). Arteriole is surrounded by haemorrhage, probably of a venular origin as arteriolar vessel wall appeared intact (in multiple sections). Scale bars: 50 μ m (all panels).

Figure 3 supplement 1. Detection of thrombi in post-mortem retinal periphery by using a combination of MSB staining (panels A-B; arrows: intravascular thrombi are stained bright pink), and anti-CD61 platelet marker immunostaining (panels C, red stained). Scale bars: 50 μ m.

Figure 4 Vascular changes in retinal vessels in malarial retinopathy.

A-I: Expression of endothelial CD34 (panel A: case n. 3, inset: case n. 25 and D: box plot), pericytic SMA (panel B: case n. 12, inset: case n. 27 and E: box plot) and pericytic PDGFR β (panel C: case n. 13, inset: case n. 26 and F: box plot) markers. Insets show normal annular staining in absence of pRBC sequestration, whereas this annular pattern is lost in the sequestered vessels seen in A-C. SMA was only reported for venules as it does not produce an annular staining pattern in normal capillaries: panel E. N=17 for CD34; N=29 for SMA and PDGFR β immunostaining. ANOVA was used to compare means. **p<0.005. Scale bars: 20 μ m (A-C), 5 μ m (insets).

Figure 5 Activation of retinal glial cells in malarial retinopathy (MR).

A-B: Anti-ICAM1 staining of MR positive cases with (case n. 16, panel A) and without (case n. 13, panel B) vessel discolouration. Haematoxylin (blue) counterstain was used. **C-D:** Anti-GFAP staining of orange-discoloured vessels in punch biopsy from MR positive case n. 5,

and in MR negative case n. 25. Haematoxylin counterstaining was omitted here. In A and C, peri-vascular activated astrocytes and Müller cells are marked with arrowheads, and asterisks label Müller cell bodies. Scale bars: 50 μ m (all panels).

Figure 6 Clinicopathological association between retinal whitening in the macula and increased VEGFR1 expression in malarial retinopathy

A-B: Immunostaining pattern in macula affected by whitening (case no 9) (low (A) and high (B) magnification; VEGFR1 +ve ganglion cell bodies indicated by arrowheads). **C:** Cluster column chart showing densitometrically-assessed intensity of immunoreactivity (“value”) of VEGFR1 expression plotted by retinal layer against whitening severity, compared to MR –ve cases. Ganglion cell layer = GCL (blue); inner plexiform layer = IPL (green); inner nuclear layer = INL (light brown); outer plexiform layer = OPL (purple). **D:** VEGFR1 levels in the GCL plotted against MR severity classification groups (grade 0 = none, 1 = mild, 2 moderate/severe). Means \pm SD are reported in both charts; ANOVA was used to compare means (N=26). * $p \leq 0.05$ and ** $p \leq 0.001$. Scale bars: 50 μ m (panel A); 20 μ m (panel B).

Figure 7. Clinicopathological association between retinal whitening in the macula and increased AQP4 expression in malarial retinopathy. **A-C:** Immunostaining pattern in the macula with (A-B, case no 13) and without whitening (C, case no 21). Parasitised vessels are marked by arrows. The vertical linear pattern indicates Müller cell immunoreactivity for AQP4. **D:** Cluster column chart showing densitometrically-assessed intensity of immunoreactivity (“value”) of AQP4 levels measured by IHC in the macula by retinal layers: nerve fibre layer = NFL (red), ganglion cell layer = GCL (blue), inner plexiform layer = IPL (green), outer plexiform layer = OPL (purple). **E:** AQP4 levels in the nerve fibre layer plotted against MR severity classification groups (grade 0 = none, 1 = mild, 2 moderate/severe).

Means \pm SD are reported in all graphs; ANOVA was used to compare means (N=26).

* $p < 0.05$ and ** $p < 0.001$. Scale bars: 50 μm (panels C, E, F and G); 10 μm (panel D).

Figure 7 supplement 1. Clinicopathological association between retinal whitening in the peripheral retina and increased AQP4 expression in malarial retinopathy. **A-C:**

Immunostaining pattern is shown in MR positive case with whitening (A, case n. 13) and MR negative case (C, case n. 23). Parasitised vessels are marked by arrows. The vertical linear pattern indicates Müller cell immunoreactivity for AQP4. **D:** Cluster column chart showing densitometrically-assessed intensity of immunoreactivity (“value”) of AQP4 levels measured by IHC in the peripheral retina by retinal layers: nerve fibre layer = NFL (red); ganglion cell layer = GCL (blue); inner plexiform layer = IPL (green); outer plexiform layer = OPL (purple). **E:** AQP4 levels in the nerve fibre layer plotted against MR severity classification groups (grade 0 = none, 1 = mild, 2 moderate/severe). For details on grading zones see Appendix 2. Means \pm SD are reported in all graphs; ANOVA was used to compare means (N=26). * $p \leq 0.05$ and ** $p \leq 0.001$. Scale bars: 50 μm (panels A-B).

Figure 8 Flow chart describing fluorescein angiography dataset

Figure 9 Visible sequestration in the retinal neurovasculature

A-D: Orange intravascular material is seen in the retinal venule (A, C) which co-localises to the intravascular filling defects on fluorescein angiography (D) (see arrows). Chart (B) shows the frequency of visible sequestration in 6 microvessel types in 259 subjects with retinopathy +ve CM and the odds ratios of death within the admission.

738 **Figure 10** Semiautomated quantitative analysis of sequestration by length of vessel
739 involved. A. Example image of semiautomated system to show vessels involved by
740 sequestration (red). B. Chart showing distribution of proportion of detected vessel affected by
741 sequestration related to survival in 251 eyes (1 eye per case).

Variable name	Units	Died			Survived			Association with death		
		Numerical characteristics			Numerical characteristics			OR	95%CI	p
Demographics										
Age (median, IQR)	months	35	23-59	136	39	27-58.75	680	0.99	0.00-1.00	0.43
Weight (median, IQR)	kg	11	9-15	137	12	10-15	680	0.97	0.93-1.02	0.22
Height (median, IQR)	cm	89	79-103	135	92	83-103	671	0.99	0.98-1.00	0.15
Sex (%)	boy	48.9		66	50.29		680	1.06	0.73-1.53	0.77
	girl	51.1		69	49.71					
Clinical										
Coma score (%)	0	23.3		32	9.85		67	3.57	2.13-5.88	<0.001
	1	41.6		57	37.7		256	2.13	1.28-3.57	0.003
	2	35.0		48	52.5		357	reference		
Respiratory distress (%)	Present	48.9		67	39.0		265	1.5	1.04-2.17	0.03
	Absent	51.1		70	61.0		415			
Convulsions at admission (%)	Present	12.4		17	14.9		98	0.83	0.45-1.44	0.51
	Absent	87.6		120	85.4		574			
Temperature (median, IQR)	degrees C	38.7	37.8-39.5	137	38.9	38-39.7	680	0.89	0.77-1.03	0.12
Systolic BP (median, IQR)	mmHg	100	90-110	127	100	90-110	652	0.99	0.99-1.01	0.63
Pulse (median, IQR)	beats/min	156	136.5-170.5	137	152	136.75-169	678	1.0	0.99-1.01	0.98
Duration of coma (median, IQR)	Hours	7	4-18	110	7	4-17	558	0.99	0.98-1.01	0.29
Duration of fever (median, IQR)	Hours	48	33.25-72	130	60	43.25-72	652	0.99	0.99-1.00	0.09
Hypoglycaemia on ward (%)	Present	14.6		20	7.81		53	2.02	1.16-3.5	0.012
	Absent	85.4		117	92.1		626			
Laboratory										
Parasitaemia (median, IQR)	#cells	79052	16695-357000	134	68076	11700-298000	649	1.0	0.99-1.00	0.27

Variable name	Units	Died			Survived			Association with death		
White cell count (median, IQR)	#cells	11300	6925-18225	120	9200	6600-13725	630	1.0	1.00-1.00	0.004
Haematocrit (median, IQR)	%	19.5	15-24.75	136	20	15.8-25	673	0.99	0.97-1.02	0.69
Lactate (median, IQR)	mmol/L	8.75	5.38-12.78	92	5.3	3.2-9.9	519	1.11	1.06-1.16	<0.001
HRP2 (median, IQR)	ng/ml	8838.5	4435.5-15102.3	120	5765	2471.5-10031	609	1.0	1.00-1.00	0.004
HIV (%)	Positive	22.5		29	14.9		88	1.66	1.03-2.66	0.036
	Negative	77.5		100	85.1		503			
Ophthalmoscopy										
Retinal haemorrhage (%)	>50	16.0		22	4.7		32	3.4	1.78-6.5	<0.001
	21 to 50	11.0		15	6.50		44	1.69	0.85-3.34	0.14
	6 to 20	13.1		18	19.0		129	0.69	0.38-1.27	0.23
	1 to 5	32.9		45	42.9		291	0.76	0.48-1.23	0.27
	None	27.0		37	27.0		183	reference		
Macular whitening (%)	>1	23.9		32	14.8		100	2.31	1.16-4.59	0.017
	1/3 to 1	28.4		38	25.1		170	1.61	0.83-3.12	0.16
	<1/3	37.3		50	45.2		306	1.18	0.63-2.22	0.61
	None	10.5		14	14.9		101	reference		
Foveal whitening (% of foveal zone)	>2/3	23.3		31	11.5		78	3.39	1.83-6.26	<0.001
	1/3 to 2/3	18.1		24	15.2		103	1.99	1.05-3.74	0.03
	<1/3	42.8		57	46.8		316	1.54	0.90-2.62	0.11
	none	15.8		21	26.5		179	reference		
Temporal whitening (%)	3	10.0		13	12.9		87	0.83	0.41-1.66	0.60
	2	24.6		32	18.4		124	1.43	0.83-2.47	0.20
	1	41.5		54	43.1		290	1.03	0.64-1.67	0.89
	none	23.9		31	25.6		172	reference		
Orange vessels, temporal quadrant (%)	present	44.6		58	21.7		145	2.9	1.96-4.3	<0.001
	absent	55.4		72	78.3		523			
White vessels, temporal quadrant (%)	present	25.4		33	24.3		162	1.06	0.69-1.64	0.78
	absent	74.6		97	75.8		506			
White capillaries	present	26.9		35	33.1		221	0.75	0.49-1.13	0.17

Variable name (%)	Units	Died		Survived		Association with death		
	absent	73.1	95	66.9	447			
Papilloedema (%)	present	39.0	53	21.8	148	2.29	1.55-3.38	<0.001
	absent	61.0	83	78.2	530			
Disc hyperaemia (%)	present	48.7	54	35.3	212	1.73	1.15-2.61	0.008
	absent	51.4	57	64.7	388			

Table 1 Associations with death in 817 subjects with admission retinal exam and retinopathy positive paediatric cerebral malaria, 137 of which died and 680 survived. Retinal features are presented for the worse eye. Estimates are from unadjusted logistic regression. $p \leq 0.01$ is bold.

Clinicopathological investigation (per MR feature)	Number of cases analysed	Number of retinal layers analysed	Number of vessels counted
<i>Vessel changes (H&E; GFAP; FGN; ICAM-1)</i>			
PO block analysis	27	--	100
Calotte analysis	6	--	100
Punch biopsies	4	--	50
<i>Retinal whitening (VEGFR1; AQP4)</i>			
Macular analysis	20	4	--
Peripheral retinal analysis	21	4	--

Table 2. Summary of clinicopathology dataset

Case n.	MR ^a Grade	Eye ^b	Vessel changes								
			(Q) ^c	Vessels ^d	Localization ^e	Haem ^f	Macular whitening	Central retinal whitening (overall score) ^g	Peripheral whitening (score)	Whitening: retinal quadrants	Papill-oedema ^h (score)
1	2	RE	4 Q	Ven+Cap	All quadrants	>50	1/3-1 DA	4	3	4 Q	2
2	2	RE	4 Q	Ven+Cap	All quadrants	1-5	≥1 DA	6	3	4 Q	2
3	2	LE	4 Q	Ven	All quadrants	1-5	≥1 DA	6	1.75	4 Q	2
4	2	RE	4 Q	Ven	All quadrants	>50	1/3-1 DA	5	1.5	T+N	0
5	2	RE	3 Q	Ven+Cap	T+N+S	1-5	≥1 DA	6	2.7	T+N+S	0
6	2	RE	2 Q	Ven	T+S	>50	<1/3 DA	2	0.75	T+S	2
7	2	LE	None	None	0	6-20	≥1 DA	6	0.25	T	2
8	2	RE	None	None	0	0	≥1 DA	6	2	4 Q	2
9	2	LE	4 Q	Ven+Cap	All quadrants	0	≥1 DA	6	1	4 Q	0
10	2	LE	None	None	0	21-50	1/3-1 DA	4	1.5	4 Q	0
11	2	LE	3 Q	NA	NA	0	≥1 DA	4	2	4 Q	0
12	2	LE	None	None	0	6-20	1/3-1 DA	4	0	0	2
13	2	LE	None	None	0	1-5	≥1 DA	6	1	4 Q	0
14	2	RE	NA	NA	NA	1-5	1/3-1 DA	4	NA	NA	2
15	2	LE	3 Q	Ven+Cap	T+N+S	1-5	<1/3 DA	2	0.7	T+N+S	0
16	2	LE	3 Q	Ven	T+N+S	1-5	<1/3 DA	2	0.5	I+N	0
17	1	RE	1 Q	None	0	0	<1/3 DA	2	1	T+S	2
18	1	RE	1 Q	Cap	T	0	<1/3 DA	2	1	4Q	0
19	1	RE	None	None	0	1-5	<1/3 DA	2	1	T+N	0
20	1	LE	None	None	0	1-5	<1/3 DA	2	0	NA	0
21	1	LE	None	None	0	None	None	0	0.25	0	0
22	0	RE	None	None	0	None	None	0	0	0	0
23	0	LE	None	None	0	None	None	0	0	0	0
24	0	RE	None	None	0	None	None	0	0	0	0
25	0	LE	None	None	0	None	None	0	0	0	0

26	0	LE	None	None	0	None	None	0	0	0	0
27	0	RE	None	None	0	None	None	0	0	0	0
28	0	LE	None	None	0	None	None	0	0	0	0
29	0	RE	None	None	0	>50	None	0	0	0	0

749 ^aMR=malarial retinopathy. Grade was defined based on percentage of retinal vessels with sequestration (4) as explained in Methods. Last
750 peripheral parasitaemia (expressed as asexual pRBCs/ μ l blood), geometric means reported) was: 42,200 (Grade 0), 43,212 (Grade 1) and 9,357
751 (Grade 2). ^bEye: RE = right eye; LE = left eye vessel changes: ^c(Q)=number of retinal quadrants affected. ^dVessels: Ven=venules;
752 Cap=capillaries. ^eLocalisation of vessel changes: I=inferior; N=Nasal; S=superior; T=temporal. ^fHem=no. of retinal hemorrhages. Extent of
753 whitening is shown for macula in disc areas (DA). ^gCentral whitening (overall score)=sum of macular and foveal whitening scores assigned as :
754 1 = <1/3DA or FA, 2 = 1/3-1DA or 1/3-2/3FA, 3 = >1DA or >2/3FA. ^hPapilloedema is the swelling of optic disc that is caused by increased
755 intracranial pressure. The significance of papilloedema in cerebral malaria is not clear; however it is the strongest risk factor for poor outcome
756 among comatose children with clinical cerebral malaria.

757 **Table 3.** Retinal pathological features and scores for 29 study subjects in the clinicopathology dataset

758

		Orange discolouration	
		+	-
Severe sequestration	+	188	5
	-	24	195

759

760 **Table 4.** Relationship between severe sequestration (pigmented/late parasitised RBCs sequestered around 360°of the lumen circumference) and
761 orange discoloration visible clinically and on gross pathology in 412 venules (diameter 10-50µm) from 9 cases.

762

763

Retinal vessel	Sequestration	Died*			Survived*			Association with death		
		n	%	total	n	%	total	OR	95%CI	p
large venules	present	26	86.7	30	172	79.3	217	1.70	0.56-5.12	0.35
	absent	4	13.3		45	20.7				
small venules	present	29	96.7	30	211	98.1	215	0.88	0.71-1.09	0.23
	absent	1	3.33		4	1.86				
post-capillary venules	present	25	96.2	26	201	98.5	204	0.37	0.04-3.70	0.4
	absent	1	3.85		3	1.47				
pre-capillary arterioles	present	19	76.0	25	109	56.2	194	2.47	0.94-6.45	0.065
	absent	6	24.0		85	43.8				
small arterioles	present	15	51.7	29	93	42.9	217	1.43	0.66-3.11	0.37
	absent	14	48.3		124	57.1				
large arterioles	present	9	30.0	30	29	13.2	219	2.81	1.17-6.72	0.02
	absent	21	70.0		190	86.8				

764

765 **Table 5** Frequency of intravascular filling defects (worse eye) on fluorescein angiography manual grading by involvement of retinal vessel in
766 259 children with MR positive disease and FA within 24 hours of admission and unadjusted association with death (n=35) and coma recovery of
767 consciousness (BCS ≥ 3 ; n=225).

768	Summary of material provided in the appendix
769	Appendix 1 Supplementary pathology methods
770	Appendix 2 Classification of retinal zones in grading of malarial retinopathy
771	Supplementary file 1 Comparison of children without and with admission retinal exam data
772	

Appendix 1

Supplementary pathology methods

Pupil-optic (PO) nerve wax blocks were cut into sections, and H&E stained to identify retinal areas for topographical correlation and subsequent histopathology (Appendix 1 Figure 1).



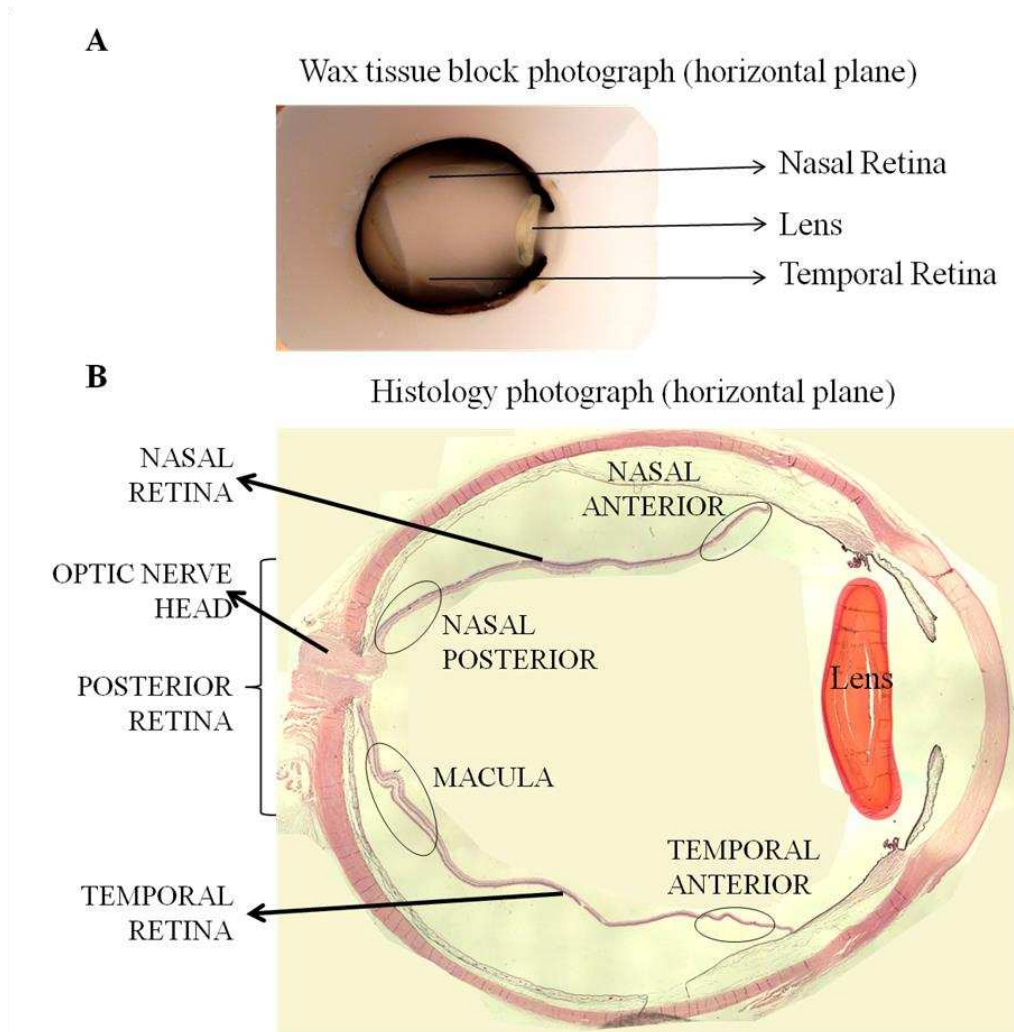

Appendix 1 Figure 1 Orientation and topographical association in whole eye histology

blocks (A) and in eye sections (B), used to perform correlation studies between fundal images and histology

Histology photographs were taken from randomly selected fields in each retinal area (macula, nasal posterior, nasal and temporal periphery) in sequential sections stained for

immunohistochemistry markers, and used to measure marker intensity (see VEGFR1 and AQP4 analyses)

The macula is clearly identifiable histologically, due to a higher density of ganglion cell nuclei compared to other retinal areas (see section below). Optic nerve head and optic disc were used as matching references in histological and clinical photographs respectively. The retinal area on the nasal side of the optic nerve head (nasal posterior, also defined as near periphery; Appendix 2 Figure 1 panel B) corresponding to retinal zone 1 in the periphery (Appendix 2). Nasal and temporal anterior areas were considered matches for zone 2-3.

Gross pathology

Eyes were examined macroscopically in 70% v/v ethanol with a dissecting microscope and orange/white discoloration of retinal vessels, intravascular material and retinal haemorrhages were recorded photographically. Punch biopsies (N=4, see Table 2, main manuscript) were performed *post-mortem* to obtain individual retinal lesions. Calottes were also used to sample individual retinal features, after sectioning into small tissue strips (N=7).

Tissue samples were dehydrated and embedded in paraffin wax. Sections, 3-4µm thick, were cut with a manual rotary microtome for staining.

Immunohistochemistry and microscopic pathology

Sections were deparaffinised, rehydrated and stained with standard hematoxylin-eosin (H&E) or with the indirect immunoperoxidase technique (see Key Resources Table for antigen retrieval treatment and list of antibodies). Endogenous peroxidases and non-specific binding were blocked by treating rehydrated sections with 0.3% v/v hydrogen peroxide (15 minutes; Dako) and 20% v/v goat serum (Sigma Aldrich) respectively. Ready-to-use Dako EnVisionTM+ System-HRP was used for immunostaining (Key Resources Table). Anti-rabbit-HRP and anti-mouse-HRP secondary antibodies were incubated for 30 minutes. Negative and positive control experiments were run in parallel using, respectively, isotype

control antibodies on retinal samples or tonsil. Other ocular tissues, such as optic nerve, choroid and ciliary body, were used as internal positive or negative controls. Microscopic investigations were carried out with an Olympus BX60 system microscope. Images were taken with an Olympus DP71 microscopic digital camera and cell imaging software (Olympus).

Retinal layers

The retina is customarily divided into ten layers identifiable on H&E stained light microscopy (Appendix 1 Figure 2).



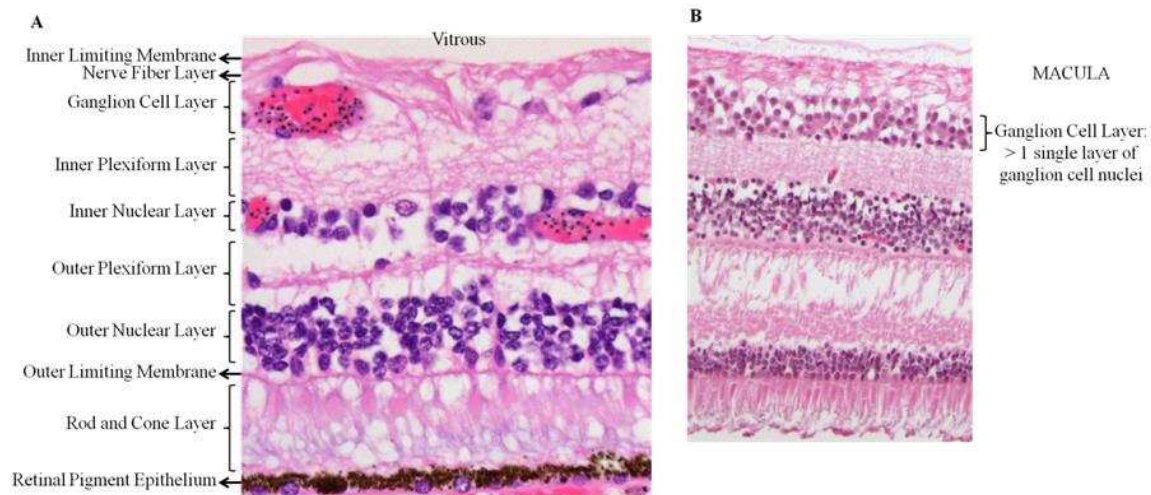

Appendix 1 Figure 2: Panel A: retinal structure on light microscopy (H&E staining). Panel B shows the specific feature of >1 cell thickness in the ganglion cell layer, used to identify the macula.

Retinal layers from inner to outer are: inner limiting membrane, nerve fibre layer (NFL), ganglion cell layer (GCL), inner plexiform layer (IPL), inner nuclear layer (INL), outer plexiform layer, outer nuclear layer (ONL), outer limiting membrane, photoreceptor outer segments (rod and cone), retinal pigment epithelium. The retinal neurovasculature is localised in the GCL and INL, with a capillary network in each and it forms the inner blood retinal

barrier (BRB) comprising endothelial tight junctions and maintained by additional perivascular cells (astrocytes, Müller cells and pericytes. RPE tight junctions form the outer BRB. The macula is identified in histological sections by the presence of more than 1 ganglion cell nucleus in the GCL (Appendix 1 Figure 2B).

Immunohistochemistry (IHC)

The antibodies used to investigate the tissue effects of intravascular material are listed in Key Resources Table. IHC staining was quantified per retinal layer in each image by Image J 1.49v (NIH, <http://rsb.info.nih.gov/ij/>). RGB images were converted to grey scale images without changing brightness or contrast, and regions of immunolabelling were selected by density thresholding. Low and high thresholds were selected by comparison of the staining intensity on similar sections from MR negative cases, and the thresholds were kept constant between cases for each marker using internal standards. Data were reported as area of microphotographs covered by the immunolabelling, normalised against the background (eye vitreous intensity).

Appendix 2

Classification of retinal zones in grading of malarial retinopathy

Definitions of retinal zones for grading of clinical photographs and for the topographical clinicopathological study are shown in the Figure below.



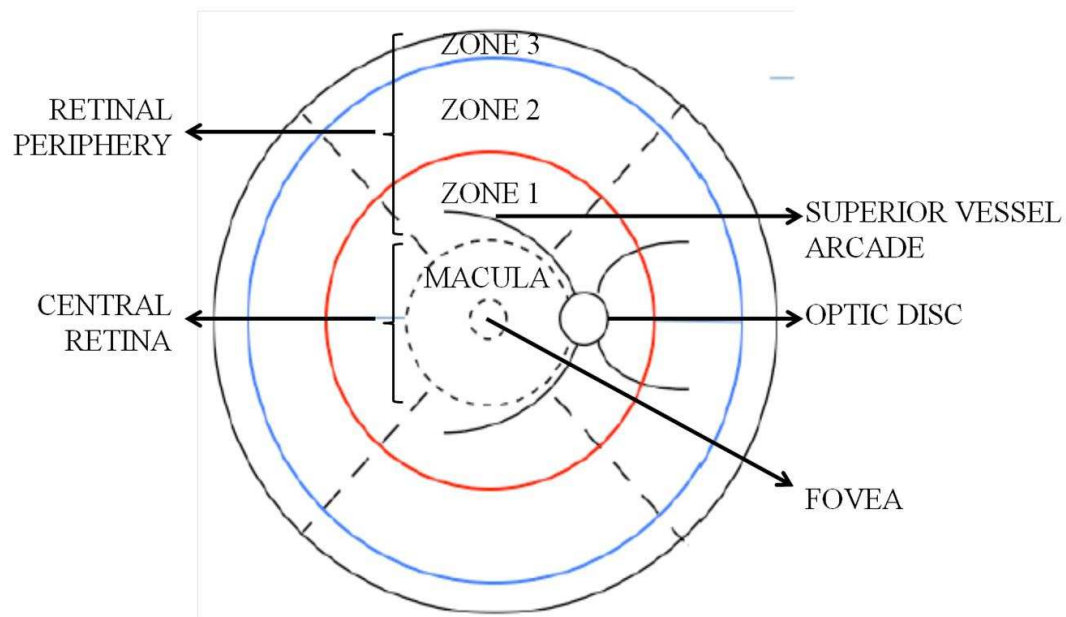

Appendix 2 Figure 1

Retinal zones used for clinical grading.

Macula: defined as the zone of retina within a circle centred on the centre of the fovea, which is the central retinal area with highest photoreceptor density. Macular boundaries are defined by vessels arcades.

Peripheral retina: defined as all retinal tissue lying outside the macular borders, divided into quadrants (temporal, superior, nasal, inferior) which are all graded separately during ophthalmoscopy. Gradeable peripheral retina was measured using zones (zones 1-3).

857 **Retinal whitening** was graded separately from the MR grade, yielding four severity grades.
858 In order to assess the extent of macular involvement in whitening, macular zones of
859 involvement were compacted into a notional circle using the optic disc as the nominal
860 equivalent of a disc area (DA). Macular whitening severity grades are: none, $< 1/3$ DA, $1/3-1$
861 DA and > 1 DA.
862 **Peripheral whitening** was also graded into 4 categories: none, Grade 1, Grade 2 and Grade 3
863 for each retinal quadrant, with a summation score to allow for the possibility of one or more
864 quadrants being unobservable.
865

866 **Supplementary file 1**

867 Comparison of children without (515) and with (1160) admission retinal exam data. Groups were compared using univariate
 868 logistic regression. Values of p are highlighted if ≤ 0.01 . *p-value calculated by Kruskal-Wallis test instead of logistic
 869 regression.

Variable name	Units	Children without admission eye exam			Children with admission eye exam			Odds of no retinal exam		
		Numerical characteristics	n		Numerical characteristics	n		OR	95%CI	p
Demographics										
Age (median, IQR)	months	34	22-55	514	39	25-60	1158	1.01	1.00-1.01	<0.001
Weight	kg	11.8	9.4-14.2	515	12	10-15	1160	1.03	1.01-1.06	0.005
Height	cm	89	78-100	503	91	81-103	1141	1.01	1.00-1.02	0.001
Sex	boy	49.7		256	48.7		563			
(%)	girl	50.3		259	51.3		594	1.04	0.85-1.28	0.69
Clinical										
Coma score	0	16.1		83	12.7		148			
	1	42.9		221	39.7		461	1.17	0.86-1.60	0.37

Variable name	Units	Children without admission eye exam			Children with admission eye exam			Odds of no retinal exam		
		Numerical characteristics	n		Numerical characteristics	n		OR	95%CI	p
(%)	2	41.0		211	47.5		551	1.46	1.07-2.00	0.017
Respiratory distress (%)	absent	58.5		299	61.6		714			
	present	41.5		212	38.4		445	0.88	0.71-1.09	0.23
Convulsions at admission (%)	absent	83.5		429	82.9		954			
	present	16.5		85	17.1		197	1.04	0.79-1.38	0.78
Laboratory										
Parasitaemia	#cells	78396	15330-	500	68012	11250-	1108	1	0.99-1.00	0.10
White cell count	#cells	9800	6800-	470	9700	6800-	1058	0.99	0.99-1.00	0.69
Haematocrit	%	22	16-28	511	22	17-28	1150	1	0.99-1.02	0.50
Lactate	mmol/L	7	3.4-12.1	321	5.6	3.2-9.4	821	0.95	0.92-0.98	<0.001
HRP2	ng/ml	6915	3312-	152	5855	2360-	774	0.99	0.99-1.00	0.06
HIV	negative	84.3		360	84.5		850			
(%)	positive	15.7		67	15.5		156	0.99	0.72-1.35	0.93
Outcomes										

Variable name	Units	Children without admission eye exam			Children with admission eye exam			Odds of no retinal exam		
		Numerical characteristics		n	Numerical characteristics		n	OR	95%CI	p
Recovery status (%)	full	68.5		353	75.7		878			
	sequelae	10.7		55	8.5		99	0.72	0.51-1.03	0.07
	died	20.8		107	15.8		183	0.69	0.53-0.90	0.006
Time to consciousness	hours	16	8-40	396	16	8-36	952	0.99	0.99-1.00	0.75
Time to death	hours	8	3-24	107	17	6-31	183			0.001*

870

871

872

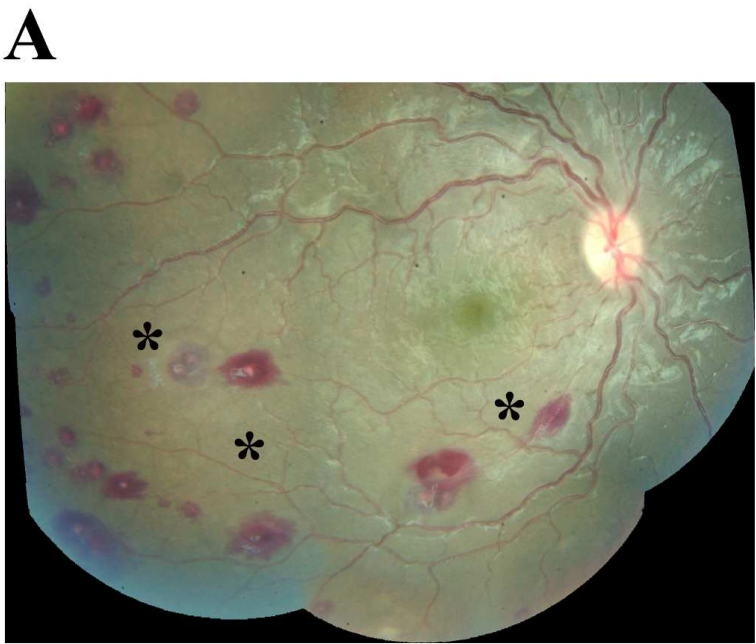

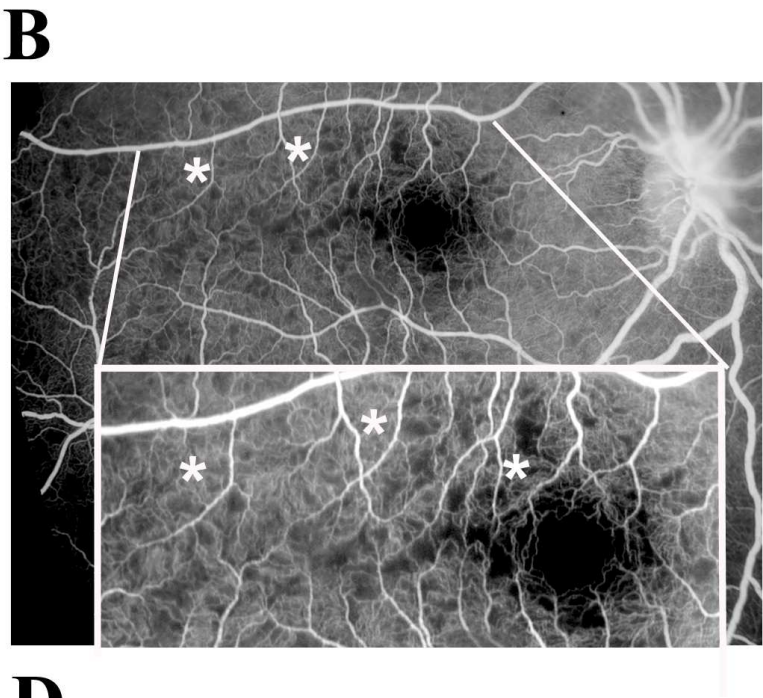

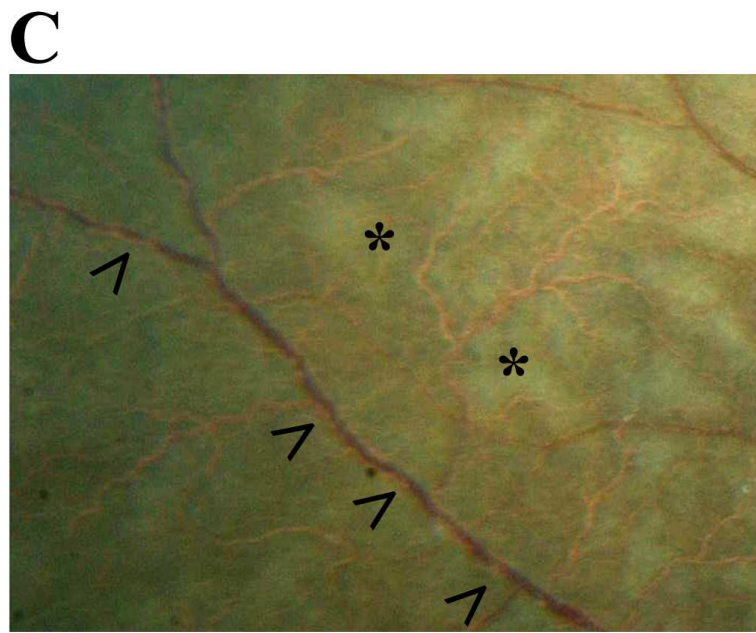

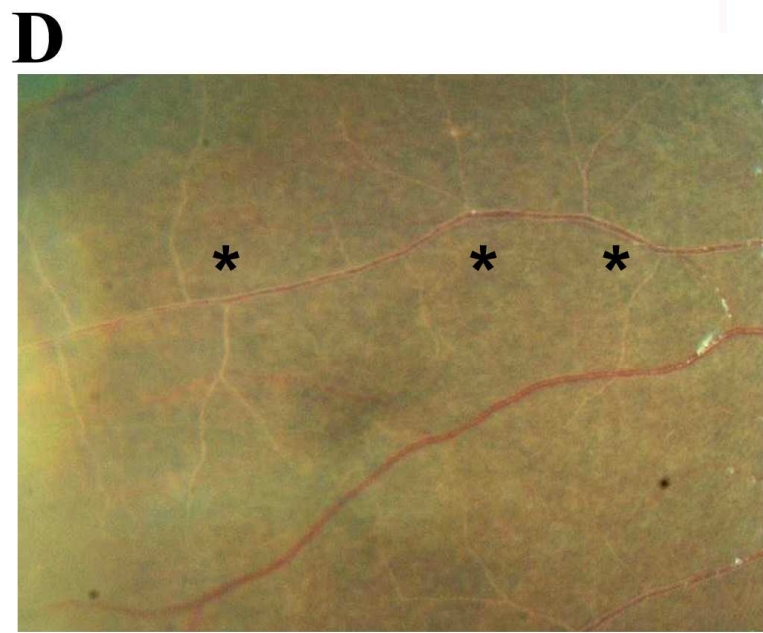

Figure 1

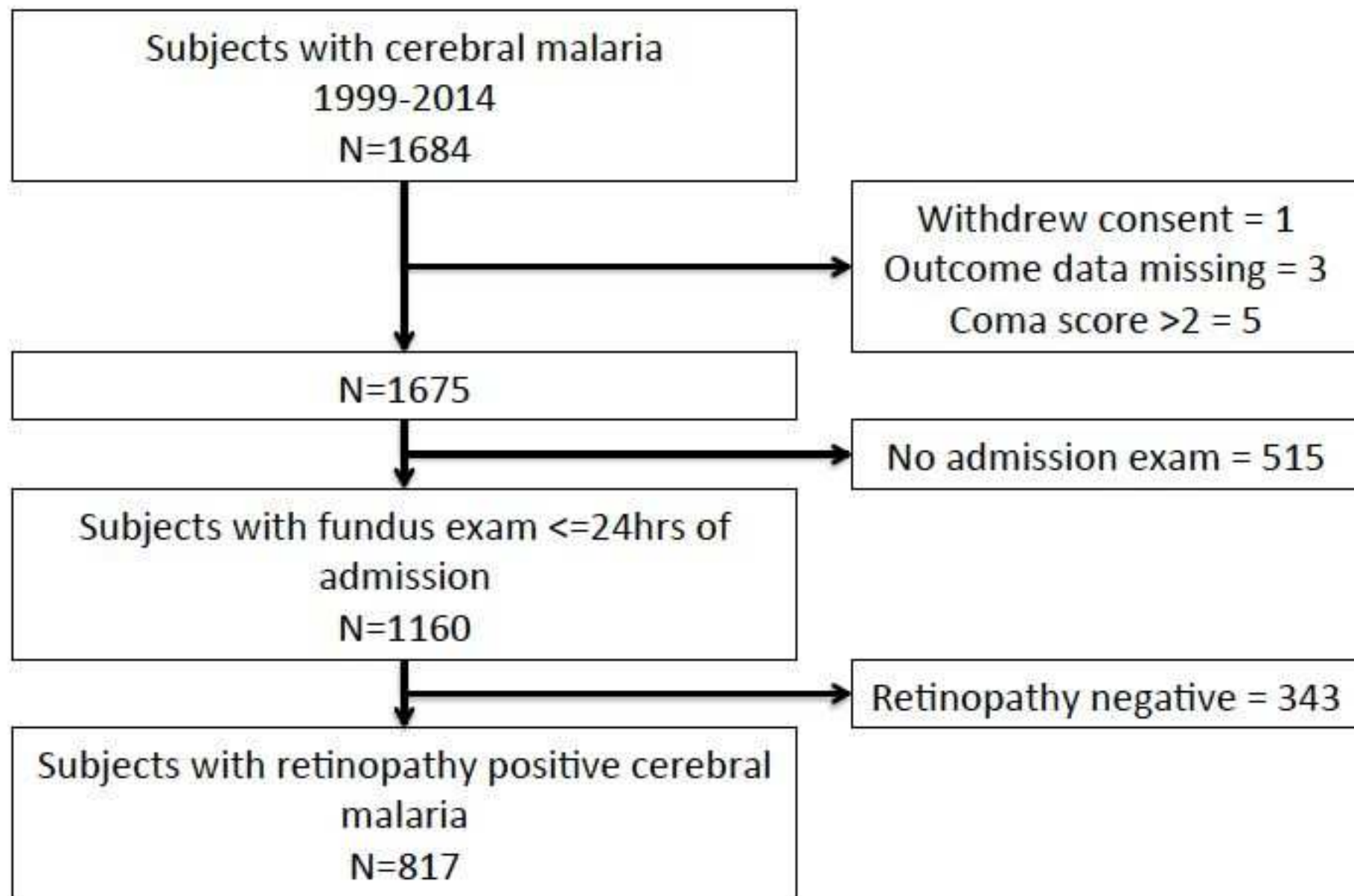

Figure 1 supplement 1

A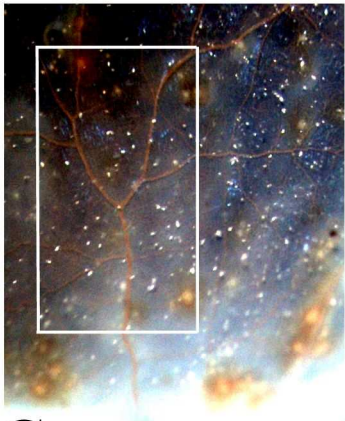 **B**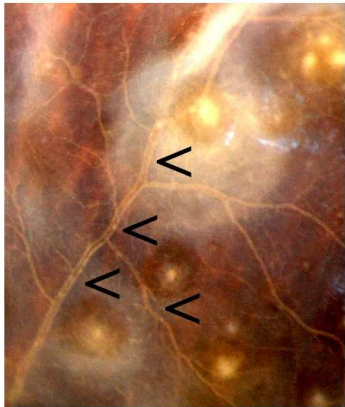 **C**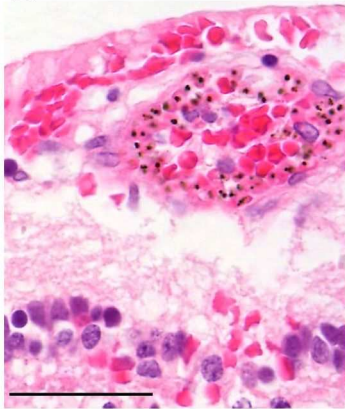 **D**

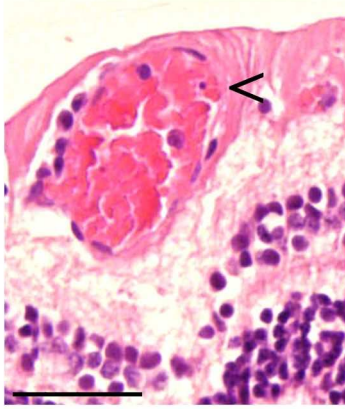

Figure 2

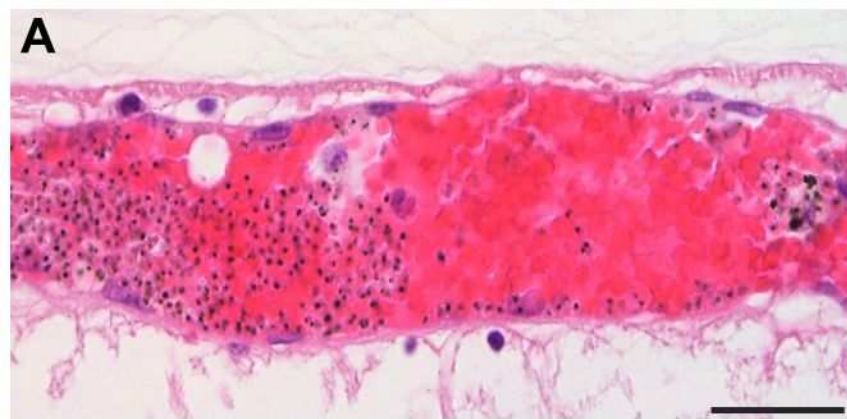

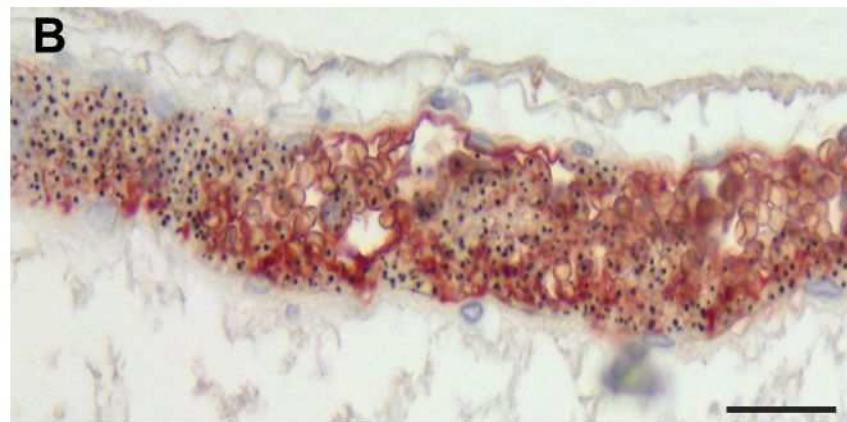

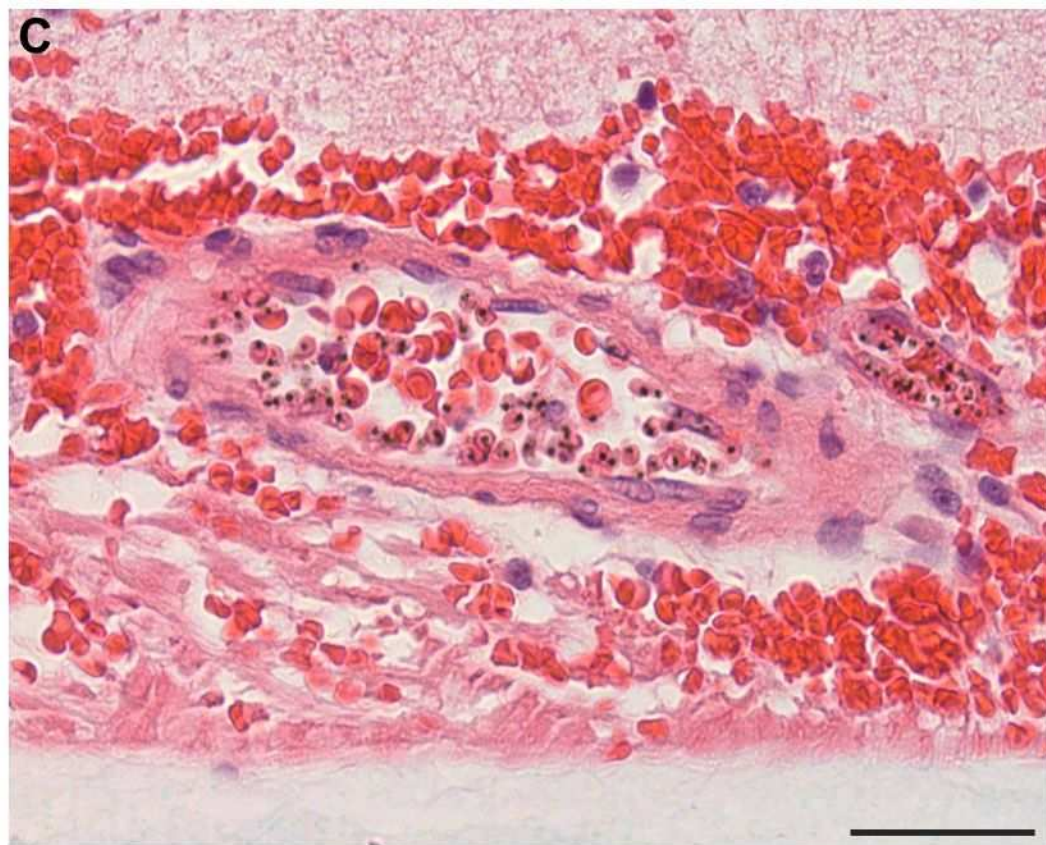

Figure 3

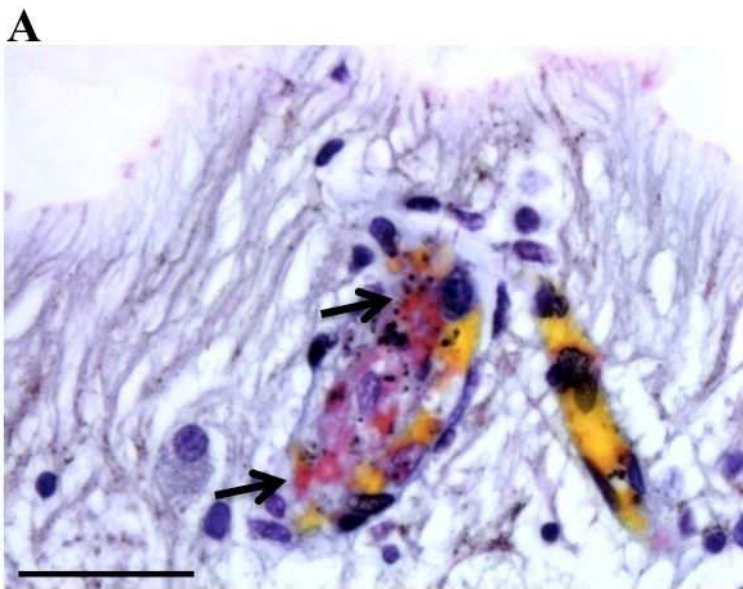

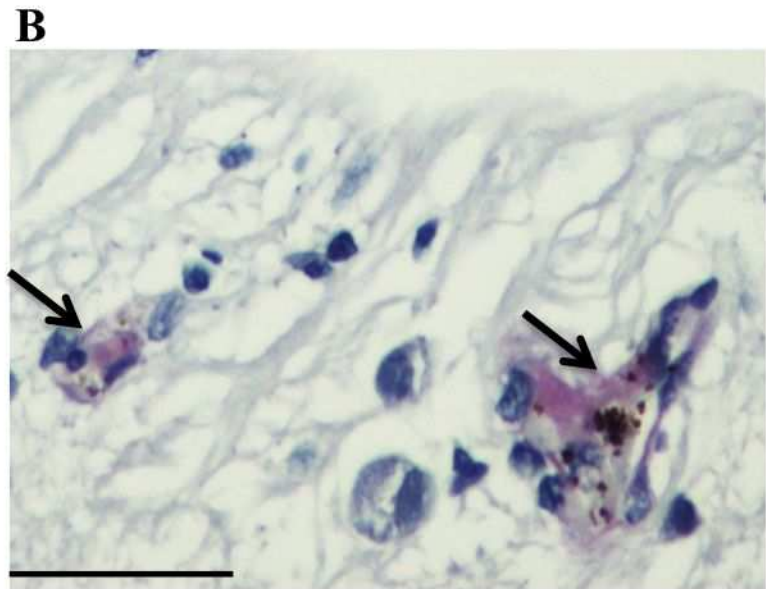

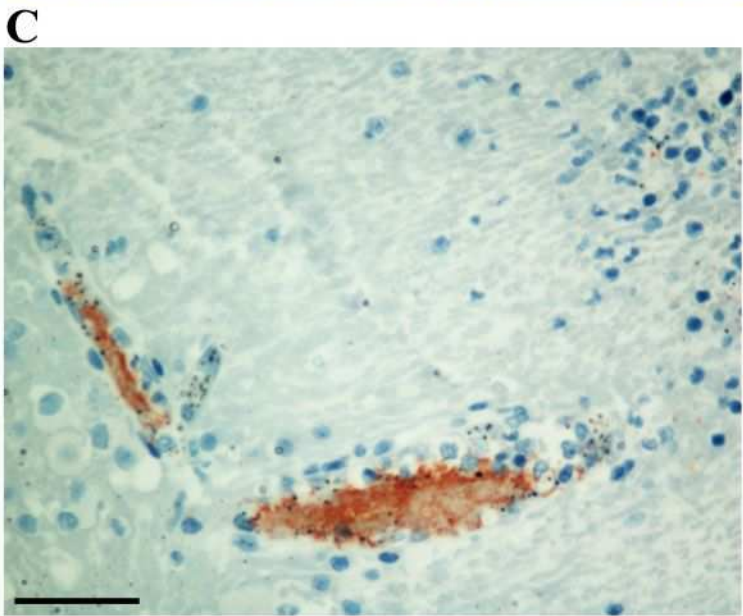

Figure 3 supplement 1

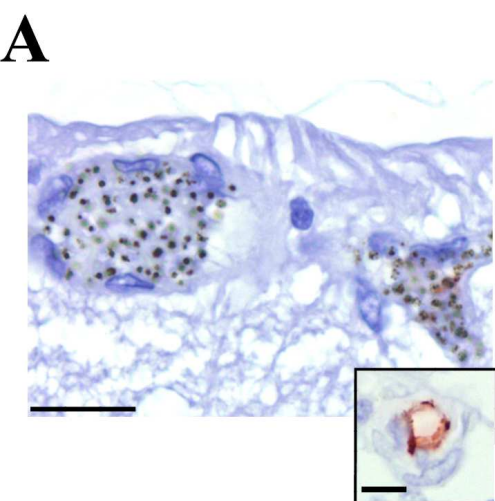

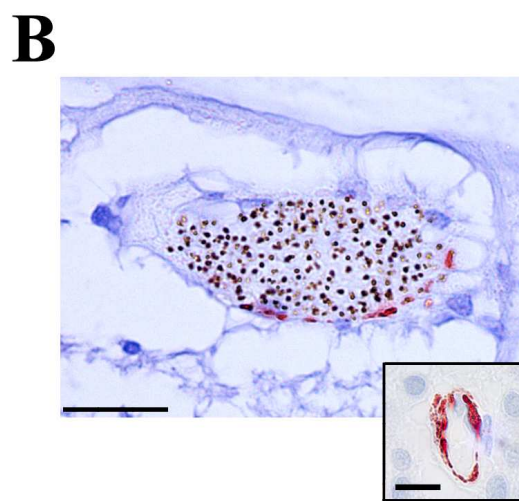

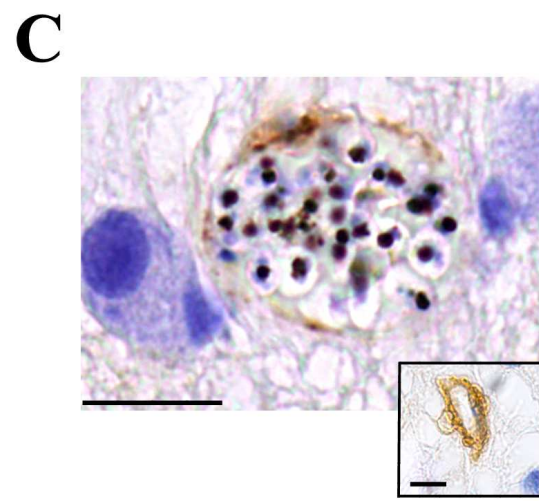

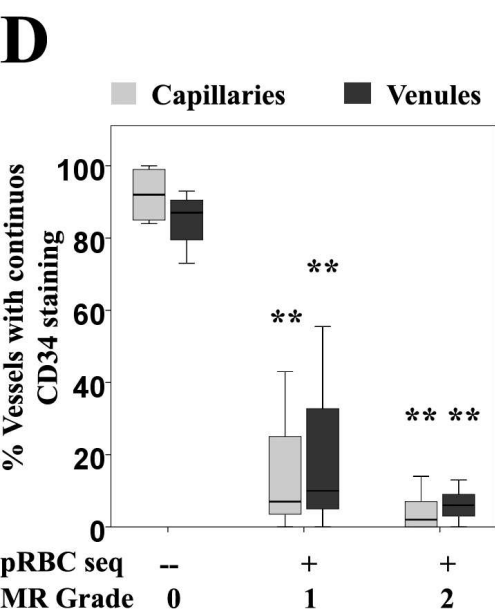

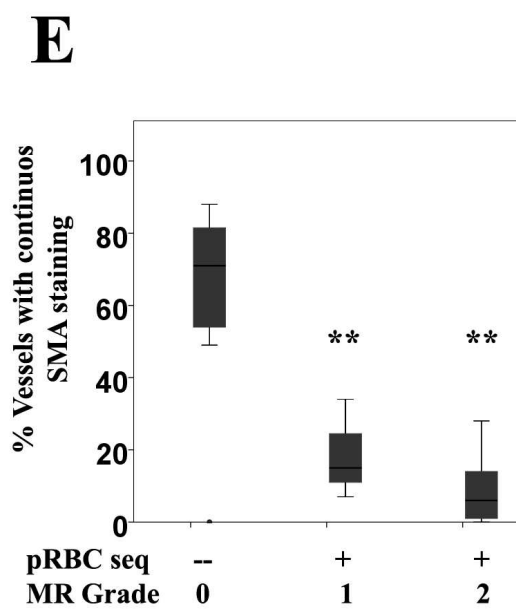

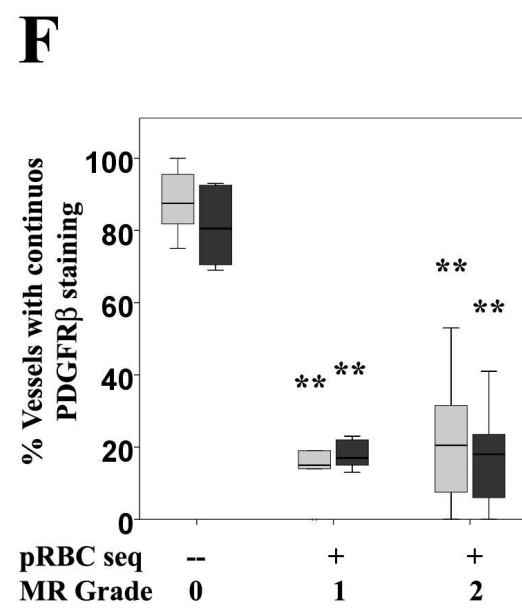

Figure 4

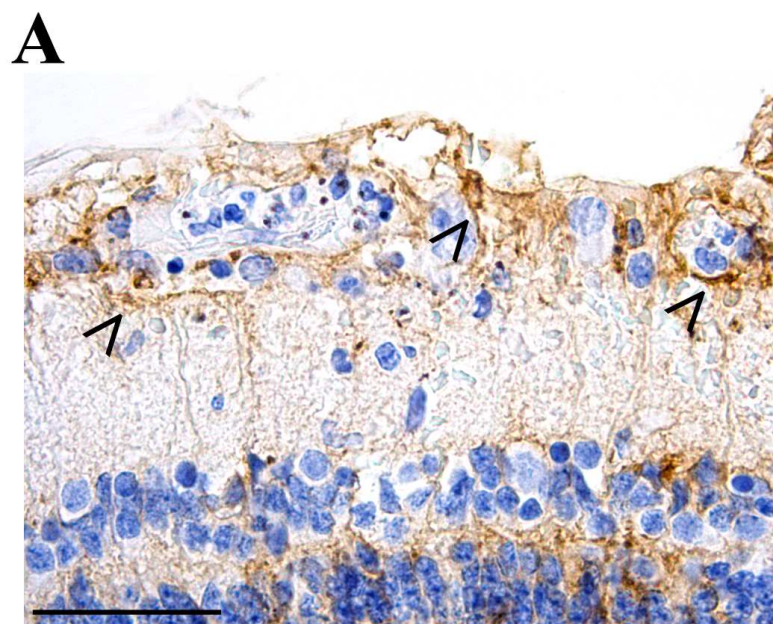

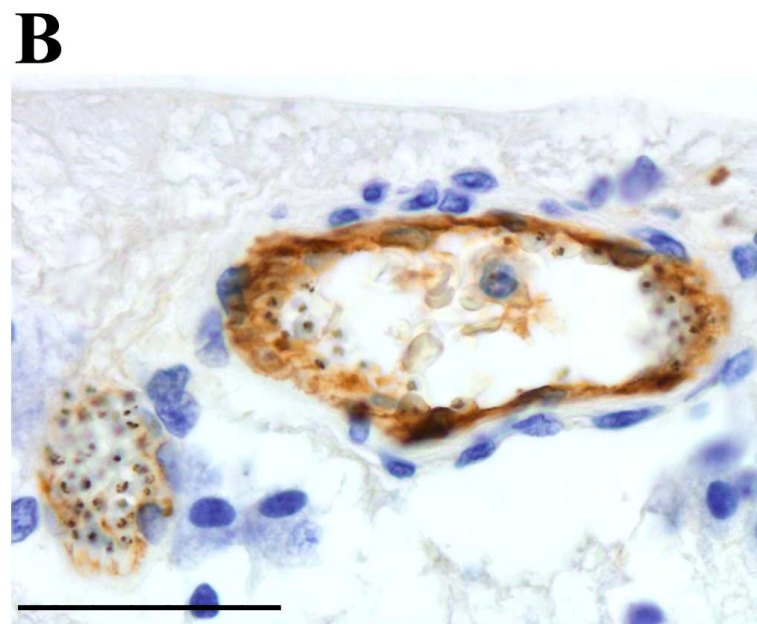

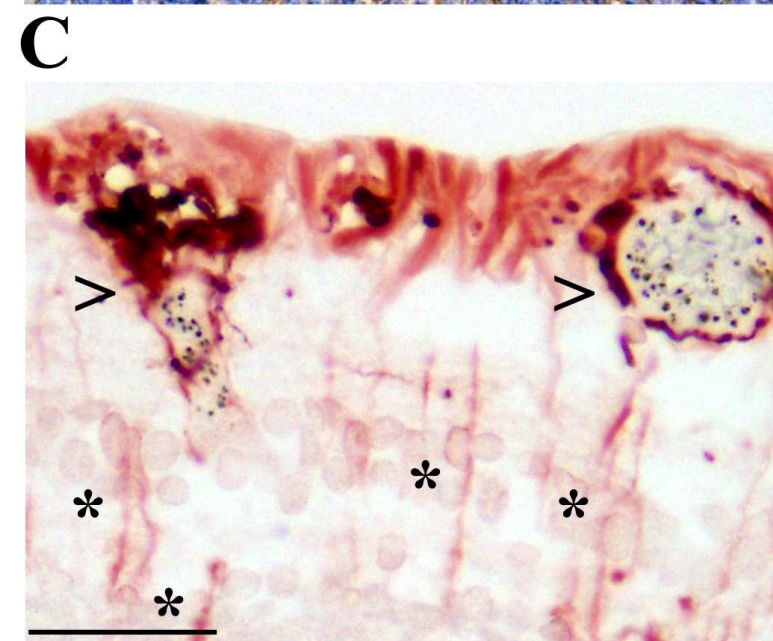

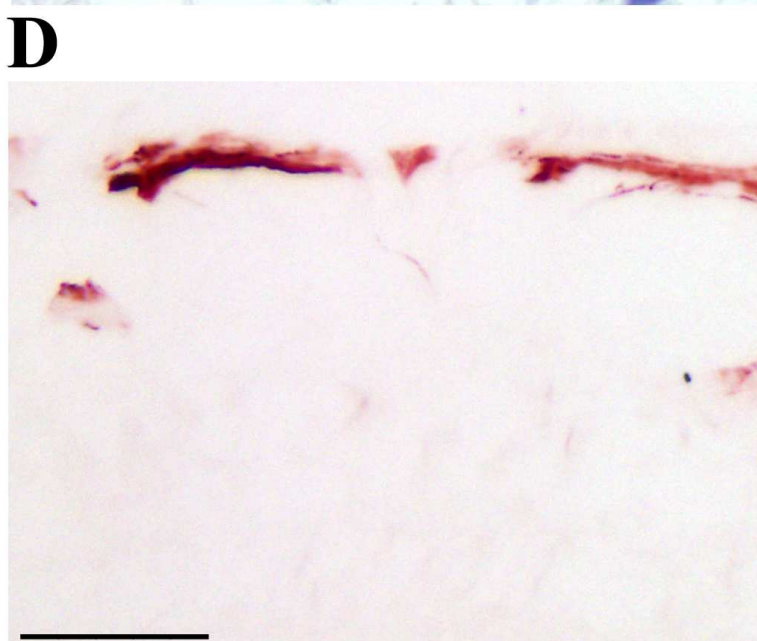

Figure 5

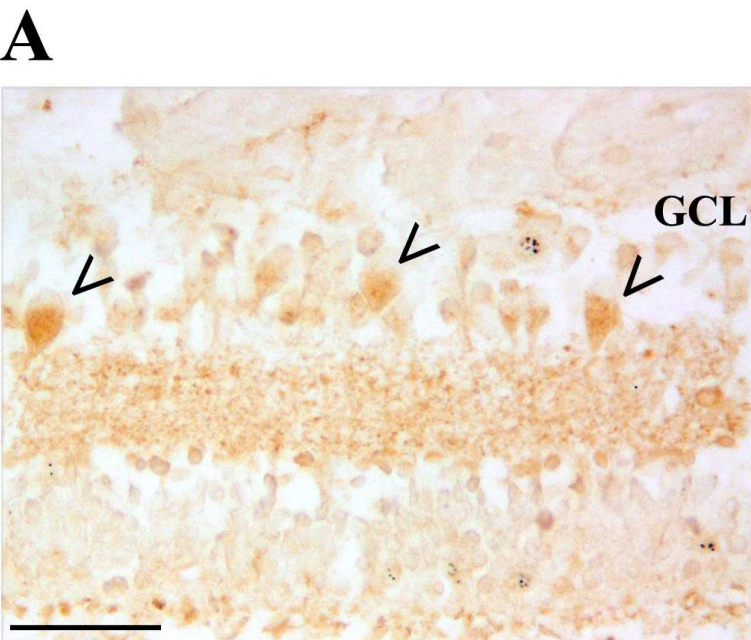

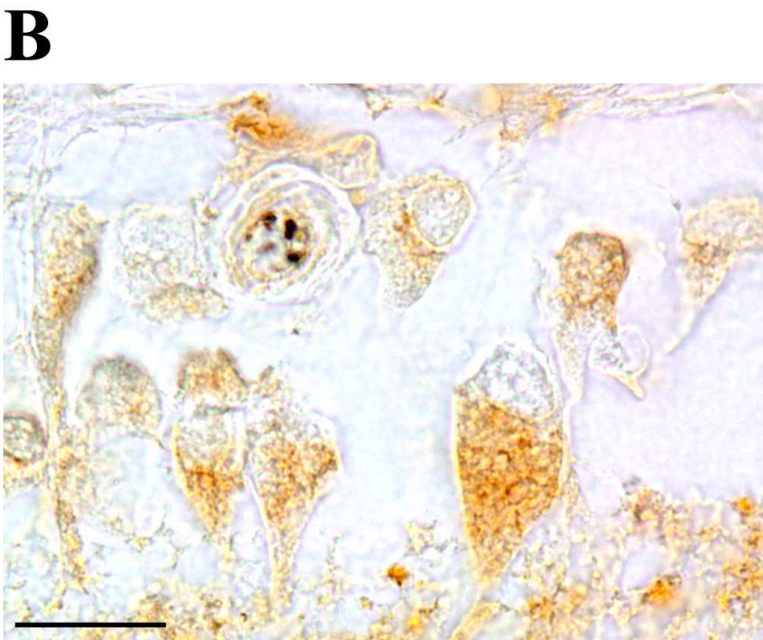

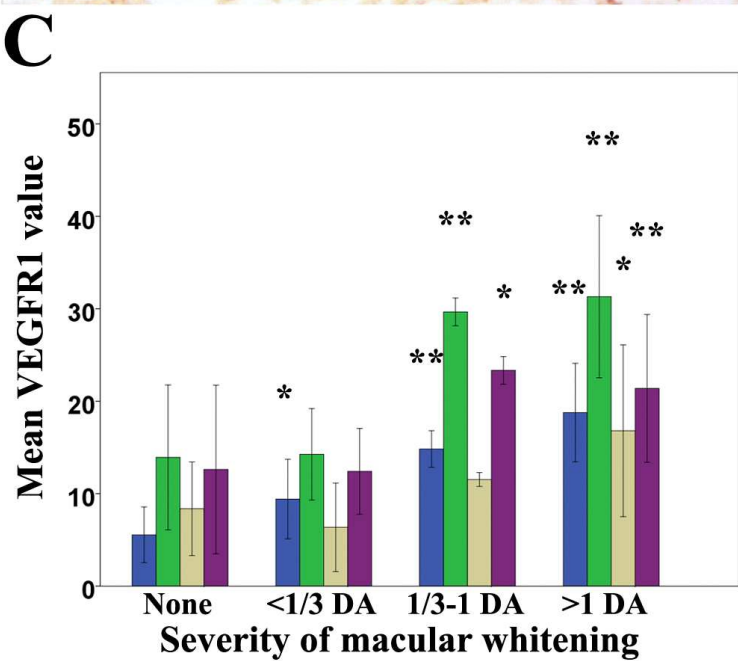

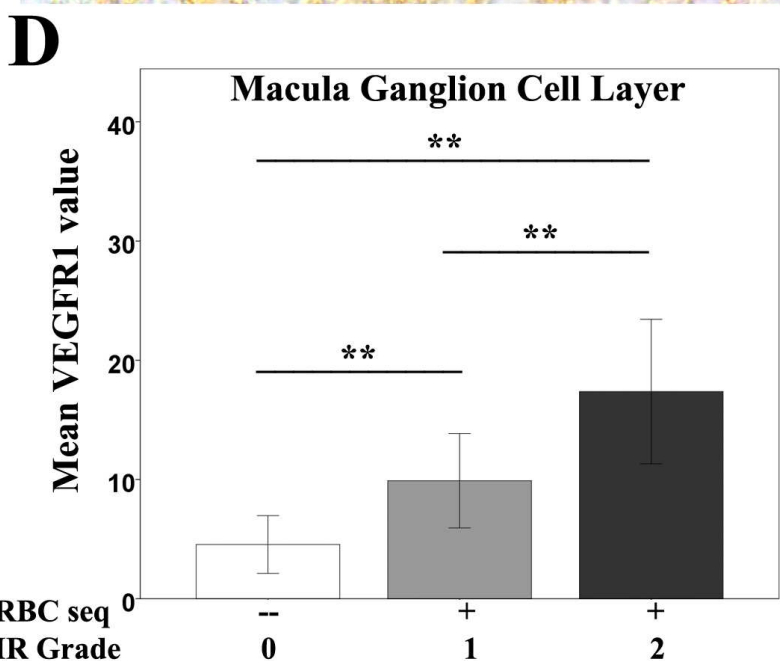

Figure 6

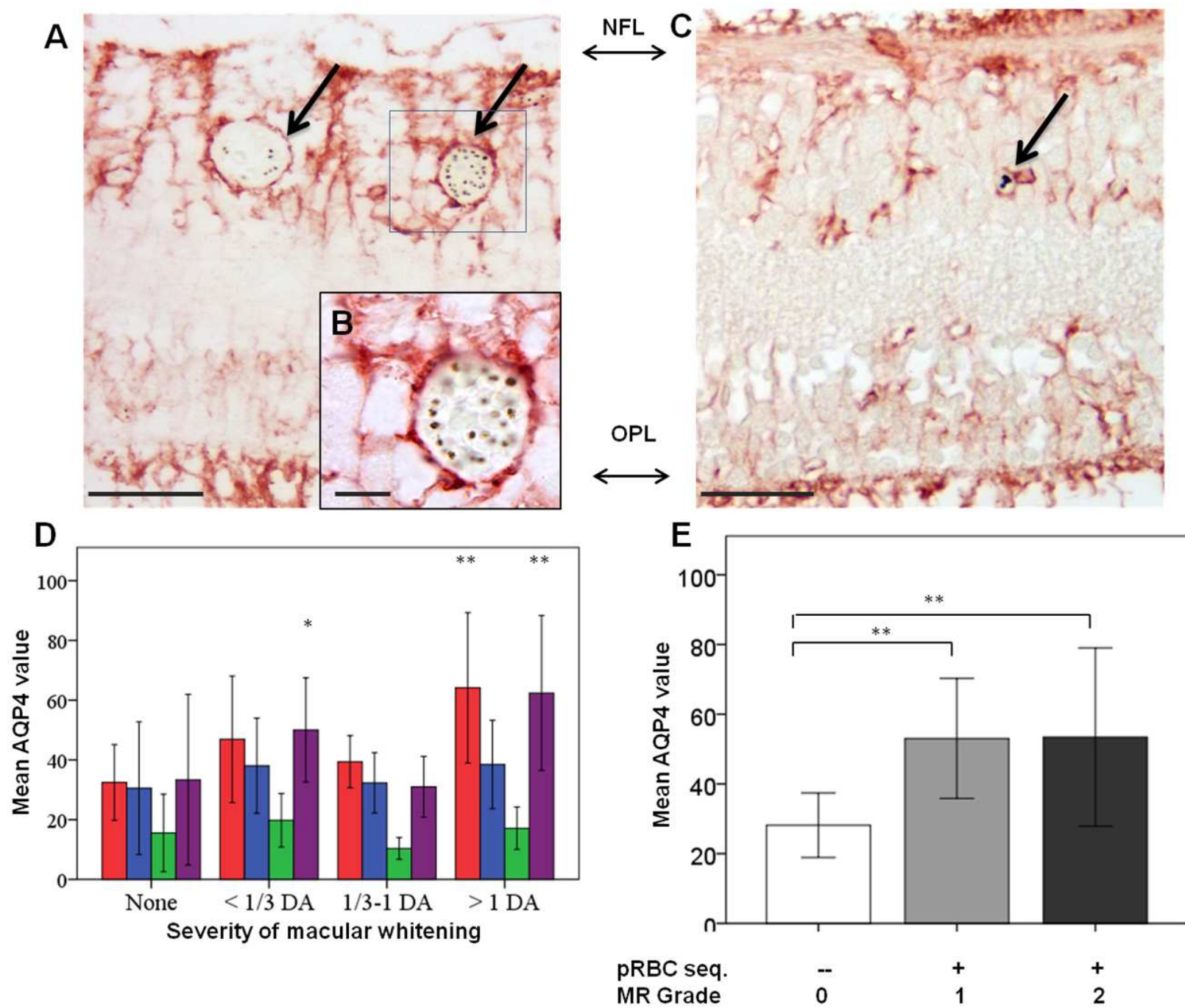

Figure 7

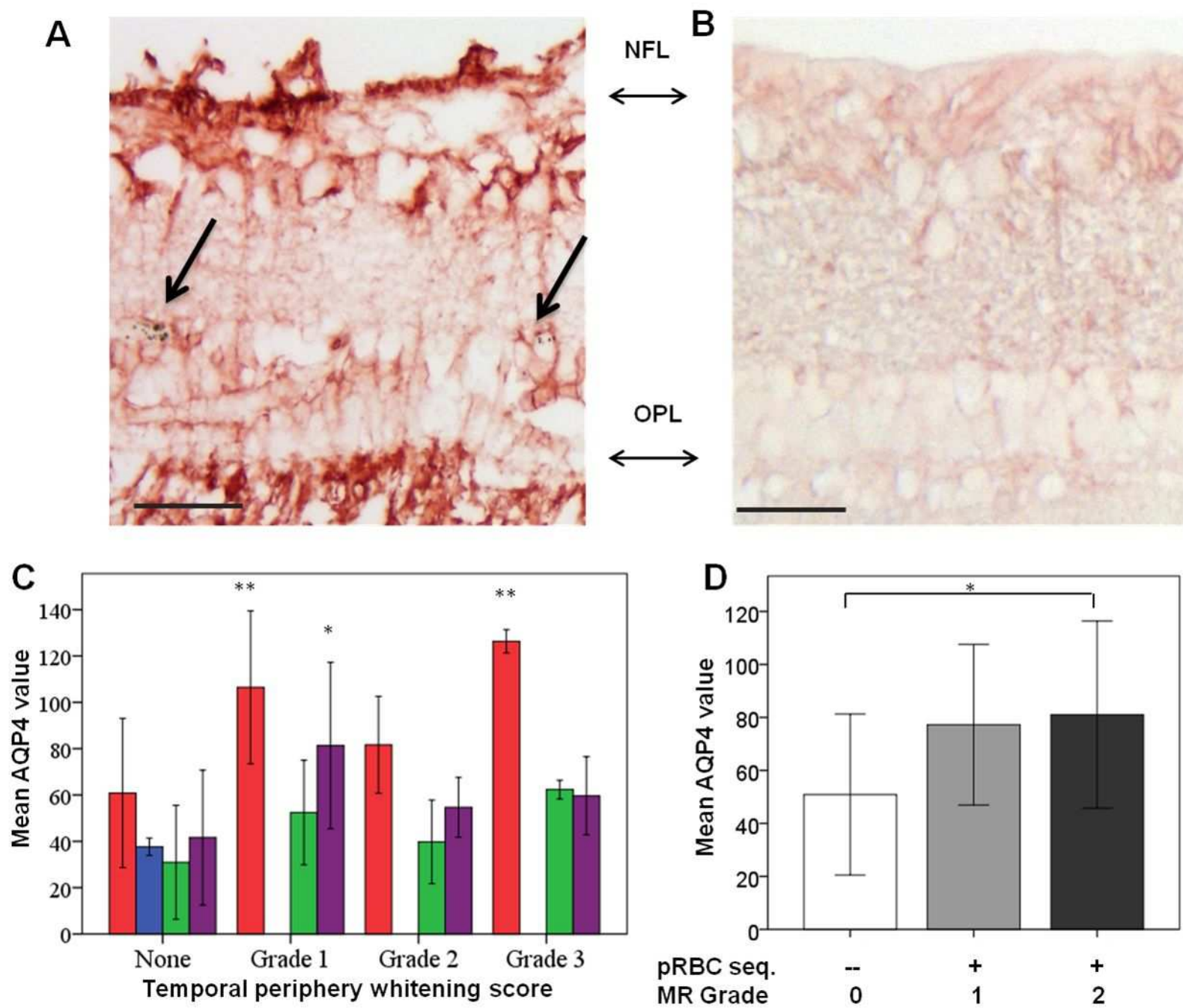

Figure 7 supplement 1

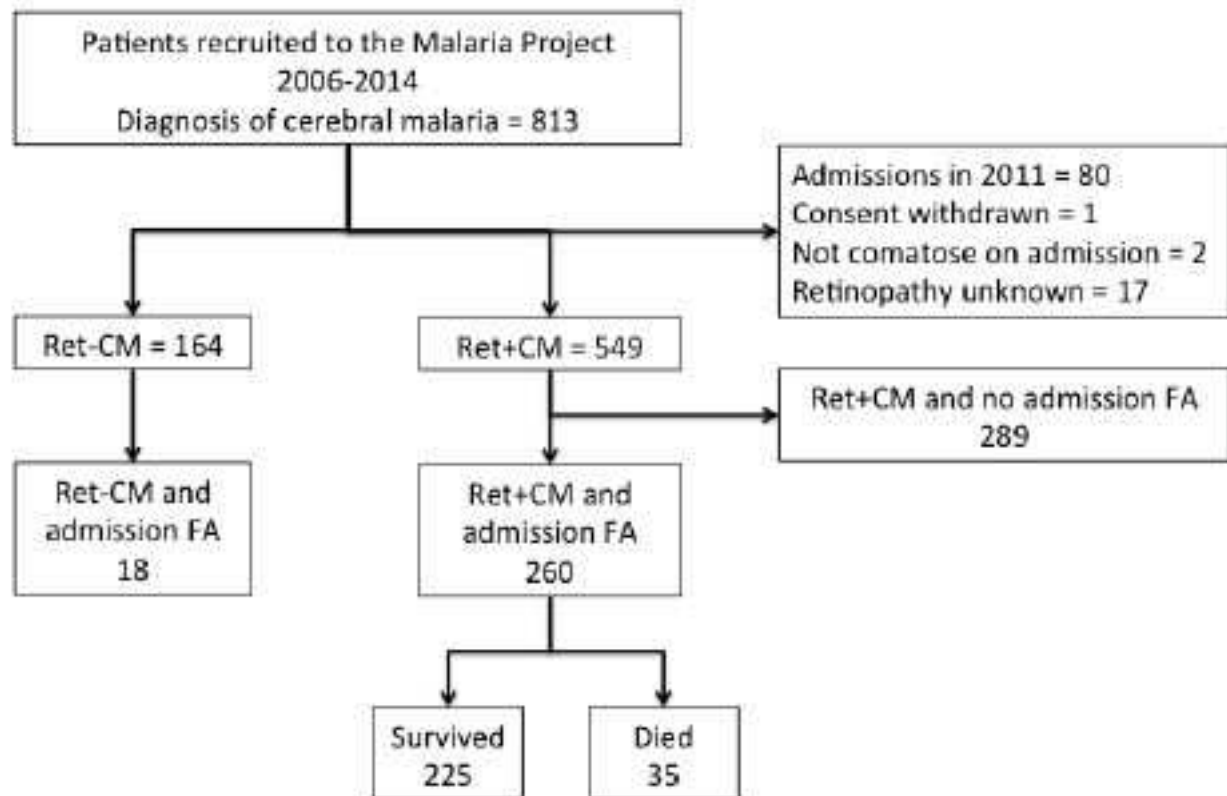

Figure 8

A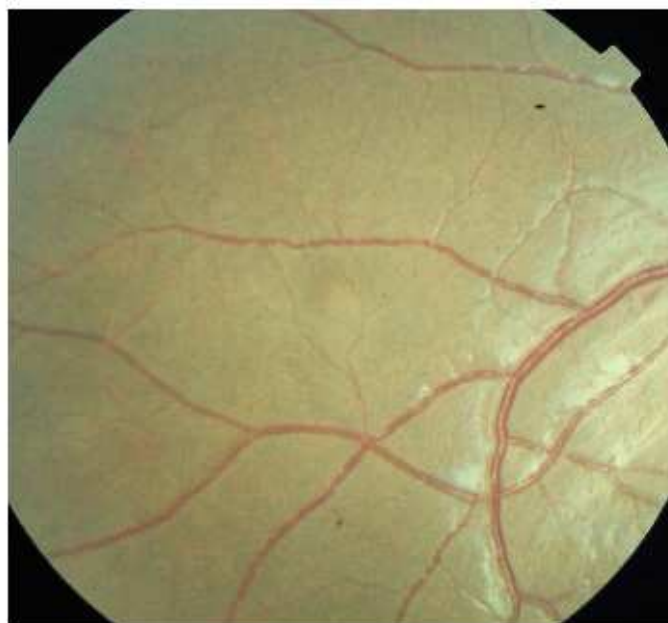 **B**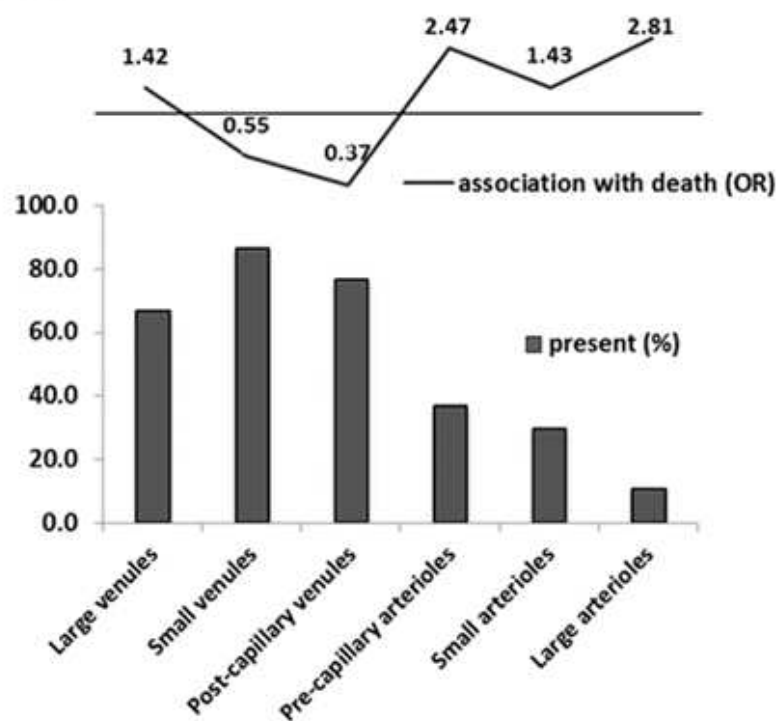 **C**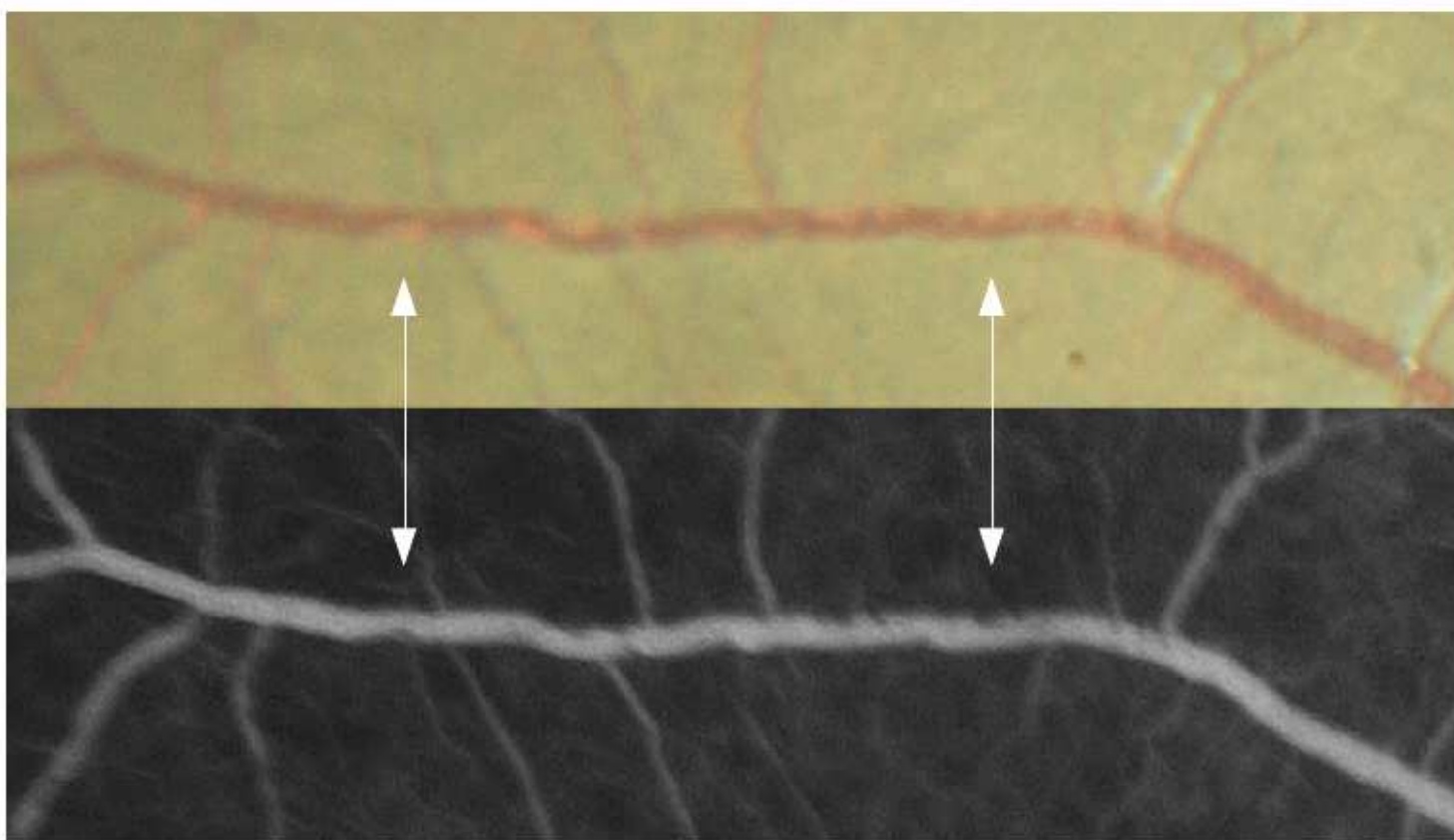 **D****Figure 9**

A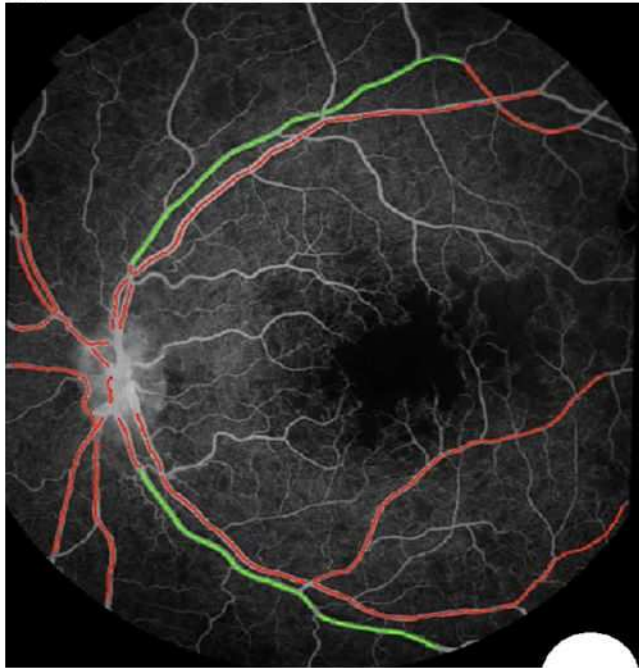 **B**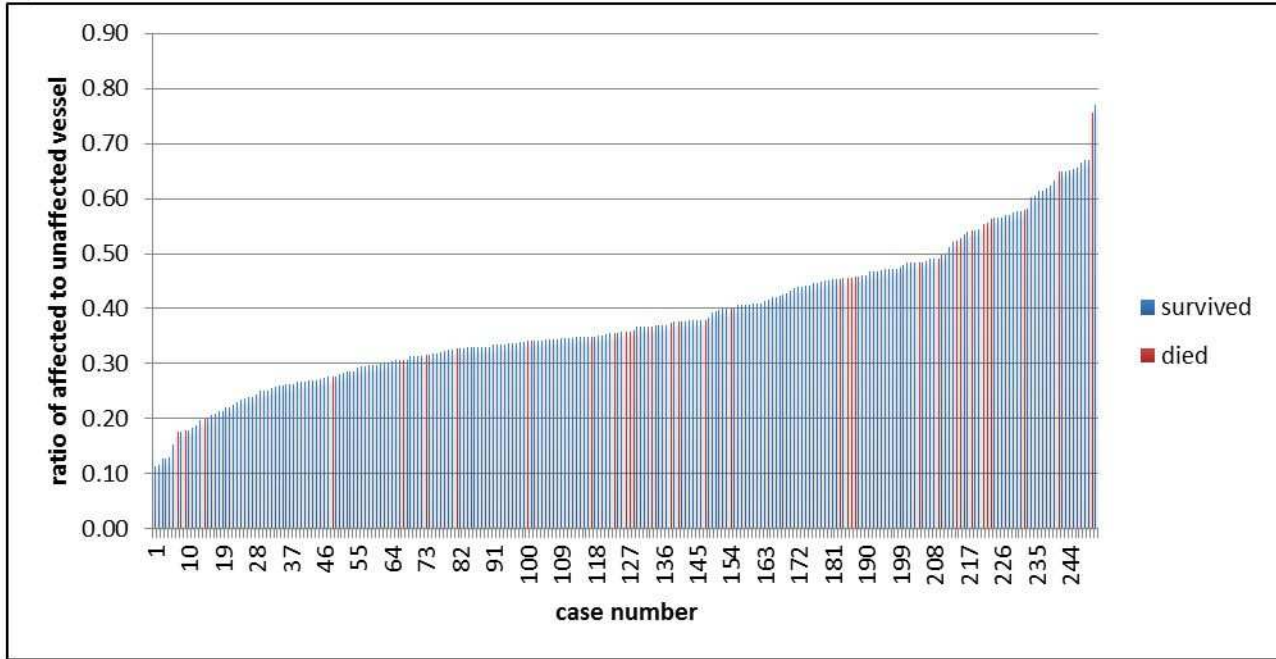 **Figure 10**